

(19) World Intellectual Property Organization
International Bureau



(43) International Publication Date
1 November 2001 (01.11.2001)

PCT

(10) International Publication Number
WO 01/80865 A2

(51) International Patent Classification⁷: **A61K 35/00**

(21) International Application Number: **PCT/US01/13267**

(22) International Filing Date: **24 April 2001 (24.04.2001)**

(25) Filing Language: **English**

(26) Publication Language: **English**

(30) Priority Data:
60/199,549 25 April 2000 (25.04.2000) US
60/236,106 28 September 2000 (28.09.2000) US

(71) Applicant: **OSIRIS THERAPEUTICS, INC.** [US/US]:
2001 Alicanna Street, Baltimore, MD 21231-2001 (US).

(72) Inventors: **BARRY, Francis, P.**; 2510 Pickwick Road,
Baltimore, MD 21207 (US). **MURPHY, J., Mary**; 2510
Pickwick Road, Baltimore, MD 21207 (US). **DEANS,**

Robert; 9 Kilcolman Court #303, Timonium, MD 21093
(US). **FINK, David, J.**; 303 Wendover Road, Baltimore,
MD 21218 (US). **MOSELEY, Annemarie**; 8607 Marburg
Manor, Lutherville, MD 21093 (US).

(74) Agents: **LILLIE, Raymond** et al.; Carella, Byrne, Bain,
Gilfillan, Cecchi, Stewart & Olstein, 6 Becker Farm Road,
Roseland, NJ 07068 (US).

(81) Designated States (*national*): AE, AG, AL, AM, AT, AU,
AZ, BA, BB, BG, BR, BY, BZ, CA, CH, CN, CR, CU, CZ,
DE, DK, DM, DZ, EE, ES, FI, GB, GD, GE, GH, GM, HR,
HU, ID, IL, IN, IS, JP, KE, KG, KP, KR, KZ, LC, LK, LR,
LS, LT, LU, LV, MA, MD, MG, MK, MN, MW, MX, MZ,
NO, NZ, PL, PT, RO, RU, SD, SE, SG, SI, SK, SL, TJ, TM,
TR, TT, TZ, UA, UG, UZ, VN, YU, ZA, ZW.

(84) Designated States (*regional*): ARIPO patent (GH, GM,
KE, LS, MW, MZ, SD, SL, SZ, TZ, UG, ZW), Eurasian

[Continued on next page]

BEST AVAILABLE COPY

(54) Title: **JOINT REPAIR USING MESENCHYMAL STEM CELLS**

Chondroprotective Repair Meniscus



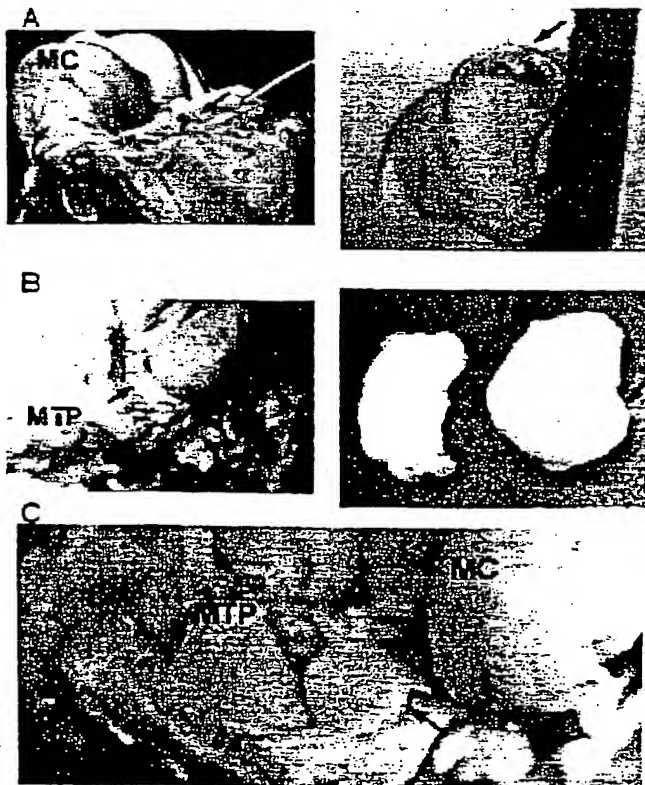

(57) Abstract: A method of repairing and/or stabilizing a joint by administering mesenchymal stem cells to the joint. Such a method provides for the regeneration of cartilaginous tissue in the joint, including meniscal tissue.

US Appl No 10/526,753
IDS Ref 5



patent (AM, AZ, BY, KG, KZ, MD, RU, TJ, TM), European patent (AT, BE, CH, CY, DE, DK, ES, FI, FR, GB, GR, IE, IT, LU, MC, NL, PT, SE, TR), OAPI patent (BF, BJ, CF, CG, CI, CM, GA, GN, GW, ML, MR, NE, SN, TD, TG).

For two-letter codes and other abbreviations, refer to the "Guidance Notes on Codes and Abbreviations" appearing at the beginning of each regular issue of the PCT Gazette.

Published:

- *without international search report and to be republished upon receipt of that report*

JOINT REPAIR USING MESENCHYMAL STEM CELLS

This application is a continuation-in-part of provisional application Serial No. 60/236,106, filed September 28, 2000, and claims priority based on provisional application Serial Nos. 60/236,106, filed September 28, 2000 and 60/199,549, filed April 25, 2000, the contents of which are incorporated herein by reference in their entireties.

This invention relates to the repair of joints, which have been injured and/or been subjected to disorders such as osteoarthritis. More particularly, this invention relates to the repair of joints to preventing or reducing subchondral bone sclerosis in a joint, and to preventing damage to the articular cartilage in a joint, and to preventing or reducing the formation of osteophytes in a joint, by administering mesenchymal stem cells to a joint which is in need of repair.

Osteoarthritis is one of the most common diseases of the joint. There is radiological evidence of the disease in approximately 70% of individuals over 65 years, with a slightly higher incidence in females. In the age range of 45-65 years, the incidence approaches 30% of the population (American Academy of Orthopedic Surgeons, 1992). Osteoarthritis is a degenerative disease involving erosion of the articular surface at the ends of bones, leading ultimately to complete loss of the cartilage surface and exposure of the subchondral bone. These changes accompany the onset of severe symptoms including loss of motion, stiffness and joint pain. Articular cartilage, once damaged, does not demonstrate significant self-repair. What

little tissue repair occurs is typically fibrous in nature and is an inadequate functional true substitute for articular cartilage. A variety of methods have been investigated to enhance the healing of defects in articular cartilage, with varying degrees of success.

Although osteoarthritis is a major disease affecting a large proportion of the population, the causative factors are unknown. Knee injuries involving the meniscus or the anterior cruciate ligament (ACL) significantly increase the development of radiographic gonarthrosis. Meniscal injury alone results in a 20-fold increase in the risk of developing osteoarthritis. In patients that suffer injury to the ACL or other ligaments in combination with meniscus rupture, there is a very high likelihood that osteoarthritis of the knee will develop. (Gillquist and Messner, Sports Med., Vol. 27, pgs. 143-156 (1999)).

Medial or lateral meniscectomy or ACL resection have been used as a means of creating instability in the knee joints leading to the development of osteoarthritic lesions of large animals such as the sheep (Ghosh, et al., Clin. Orthop., Vol. 252, pgs. 101-113, 1990; Little, et al., J. Rheumatol., Vol. 11, pgs. 2199-2209, 1997) and dog (for review see Brandt, Ann. N.Y. Acad. Sci., Vol. 732, pgs. 199-205, 1994). These animals, however, differ from humans with respect to the structure of the articular cartilage layer and subchondral bone and also in the mechanical properties of the tissue. The adult goat has the advantage of being active and having a structural and tissue organization in the stifle joint that compares well with the human knee. There are few reports in the literature demonstrating the use of the goat as a model for human osteoarthritis. In an early study, involving 4 goats, transection of the anterior cruciate ligament resulted in focal defects on the condylar cartilage (Ho, et al., Invest. Radiol., Vol. 27, pgs. 84-90, 1992). In a more recent study, however, surgical transection of the cruciate ligament failed to produce osteoarthritic changes after 8 months in young, confined goats (Rorvik and Tiege, Acta. Vet. Scand., Vol. 37, pgs. 265-272, 1996).

In an effort to develop reproducible osteoarthritic lesions in the goat stifle, goats were subjected either to ACL resection, medial meniscectomy, or

a combination of both procedures. (Murphy, et al., Transactions of the 45th Meeting of the Orthopedic Research Society, Vol. 24, page 1035 (1999)). This study was conducted in collaboration with the Tufts University School of Veterinary Medicine. A full spectrum of osteoarthritic changes occurred in the stifles of these animals and the severity of the changes was dependant on the surgical procedure used. The mildest lesions occurred as a result of ACL resection and the most severe lesions occurred as a result of the combined procedure. Medial meniscectomy alone produced moderate lesions. ACL resection resulted in osteophyte formation and other subchondral changes and fibrillation of the cartilage surface primarily on the anterior medial condyle. Medial meniscectomy also induced osteophyte formation and other subchondral changes and cartilage lesions mainly confined to the middle medial condyle. These changes were more severe than those found as a result of ACL resection. Medial meniscectomy in combination with ACL resection resulted in advanced osteoarthritic changes to both hard and soft tissue in the goat stifle after 12 weeks. Cartilage on the unprotected medial tibial plateau also was affected although there is some degree of spontaneous osteoarthritis at this site. There was no repair of the ACL or the medial meniscus in these goats after 12 weeks although there was evident fibrosis as a result of medial meniscectomy. Development of a fibrous meniscal-like tissue was observed in one animal following a combination of ACL resection and medial meniscectomy. This may have been the result of incomplete meniscectomy.

In a second study, the generation of mild osteoarthritic lesions as a result of ACL resection in the goat was investigated further. This procedure is relatively non-aggressive and potentially reversible and as such, presents an additional option for the evaluation of MSC therapy in osteoarthritis. The second study was conducted to validate that the mild osteoarthritic symptoms seen at three months progressed to a more severe form with greater damage to the articular surface at a later time. In this study, goats, which underwent unilateral ACL resection in combination with a mild exercise regime, developed symptoms of osteoarthritis in three months. The symptoms mainly were osteophytic changes with little damage to the cartilage surface.

By 6 months, there was more severe chondral damage. This confirmed that the ACL resection in the goat stifle would lead to cartilage changes similar to early osteoarthritis in humans.

Most approaches to treatment of osteoarthritis available today involve control of symptoms with little impact on erosion of the cartilage. Cell therapy offers potential opportunities for intervention by reversing or inhibiting cartilage erosion. A number of approaches are possible that involve either direct implantation of chondrocytes or the delivery of appropriate mitogens or growth factors that may stimulate host chondrocyte proliferation. Other approaches involve the delivery of cell binding or cytotactic factors to enhance the local progenitor cell population, leading ultimately to the reversal of the degradative process. Much of the work in this area has centered around so-called engineered cartilage constructs, i.e., the cultivation of chondrocytes on a biomatrix scaffold in an *ex vivo* setting, with subsequent delivery of the construct to the lesion site. Other approaches have relied upon the development of procedures involving the fixation of implanted cells beneath a sutured flap of ectopic tissue, either fascia or periosteum. None of these methods, however, is likely to be applicable in mechanically stabilizing the damaged or diseased joint.

In accordance with an aspect of the present invention, there is provided a method of repairing a joint in an animal. The method comprises administering to the joint mesenchymal stem cells. The animal may be a mammal, and in particular, may be a human or non-human primate.

The mesenchymal stem cells may be autologous to the recipient, or may be allogeneic to the recipient.

The mesenchymal stem cells may be obtained by means known to those skilled in the art. For example, the mesenchymal stem cells may be obtained from a bone marrow aspirate, and then expanded in culture. Once expanded in culture, the mesenchymal stem cells are administered to the joint.

The mesenchymal stem cells may be administered to the joint in conjunction with an acceptable pharmaceutical carrier. The selection of a suitable carrier is within the skill of the ordinary artisan. Suitable pharmaceutical carriers include, but are not limited to, hyaluronan, chemically modified hyaluronan, saline, phosphate buffered saline, chondroitin sulfate, glucosamine, mannosamine, proteoglycan, proteoglycan fragments, chitin, chitosan, or other polysaccharide or polymer material.

Applicants have discovered that mesenchymal stem cells, when administered to a joint, provide for the repair and stabilization of a damaged joint, where such damage is due to injury, inflammation, and/or a disease or disorder such as osteoarthritis, for example. The mesenchymal stem cells need not be administered in a scaffold, although a scaffold can be employed. When administered to a joint, the mesenchymal stem cells differentiate into cartilaginous tissue, including meniscal tissue. Although the scope of the present invention is not intended to be limited to any theoretical reasoning, it is believed that the mesenchymal stem cells, when administered to the joint, respond to the destructive forces on the joint, due to the missing and/or damaged tissue, whereby the mesenchymal stem cells differentiate into fibrocartilage tissue. Thus, the mesenchymal stem cells, when administered to a joint, are capable of replacing missing and/or damaged tissue in the joint, including meniscal tissue. Thus, the administration of mesenchymal stem cells to a joint provides for regeneration of cartilaginous tissue, including meniscal tissue, in the joint, thereby providing for repair and stabilization of the joint, as well as reducing pain in the joint and reducing subchondral bone sclerosis.

Thus, the mesenchymal stem cells may be administered to a joint to provide for the repair and stabilization of damaged, injured, or inflamed joints. The damage, injury, or inflammation may be associated with a disease or disorder, such as osteoarthritis, rheumatoid arthritis, gout, reactive arthritis, psoriatic arthritis, or juvenile arthritis, for example. It also may result from an osteoarthrosis or chronic disease of the joint of noninflammatory character.

Joints which may be repaired and/or stabilized, and/or in which inflammation may be reduced, include, but are not limited to, knee joints, hip joints, shoulder joints, elbow joints, ankle joints, tarsal and metatarsal joints, wrist joints, spine, carpal and metacarpal joints, and the temporal mandibular joint.

The mesenchymal stem cells are administered in an amount effective to repair and/or stabilize a joint in the recipient. In general, the mesenchymal stem cells are administered in an amount ranging from about 1×10^4 to about 1.5×10^8 , preferably from about 1×10^5 to about 1×10^8 , more preferably from about 1×10^6 to about 1×10^7 . The exact number of cells is dependent upon a variety of factors, including, but not limited to, the age, weight, and sex of the patient, the extent and severity of the damage or injury to the joint, or of the disease affecting the joint, the degree of exudation within the joint, the joint space; and other anatomical characteristics that will influence the delivery. Injury to a specific joint may be determined by common medical practice, including but not limited to X-ray and MRI data, visualization by arthroscopy, and the review of a medical history and physical examination of the patient.

The invention now will be described with respect to the drawings, wherein:

Figure 1. Effect of MSCs on the formation of meniscal-like tissue in goat knees previously destabilized by a combination of ACL resection and medial meniscectomy. Immature meniscal-like tissue (black arrow) was formed in the area between the medial condyle (MC) and medial tibial plateau (MTP) in knees, previously destabilized by ACL resection and medial meniscectomy and exposed to MSCs, of G151 (A), G154 (B) and G163 (C).

Figure 2. Effect of MSCs on the development of cartilage lesions on the middle medial condyle in goat knees previously destabilized by a

combination of ACL resection and medial meniscectomy. Cartilage lesions graded as described in Table 2 and with scores indicated in Table 3 developed on the middle medial condyle of vehicle-only goats (G102, G127, and G143, top panel left, middle and right images, respectively). MSCs injected along with the vehicle prevented the development of severe lesions at this site in several animals, for example, in the case of G151 (bottom panel, middle image) but not in all cases, as in the case of G166 (bottom panel, right image).

Figure 3. Gross appearance of tissue 6 months post-surgery.
Gross appearance of the tibial surfaces with menisci attached (A and C) and the anterior and middle medial condyle (B and D) of an osteoarthritic goat knee injected with HA (A and B) and with GFP-transduced MSCs plus HA (C and D). Arrows indicate the meniscal neotissue formed in a joint exposed to MSCs and to a synovial-like proliferation noted in a control goat knee. Asterisk indicates osteophyte formation.

Figure 4. Histological Analysis of Meniscal Neotissue.
Fluorescence micrographs of meniscal tissue show GFP-positive cells at the condylar surface of the meniscal neotissue (B and C). A negative micrograph was taken of the posterior of the cut tissue not exposed to the joint environment. Cells in the center of the tissue bound the anti-Type II collagen antibody (D through F). Original magnification was 200x for A through E and 100x for F.

Figure 5. Histological analysis of the middle medial condyle of 3 – month goats that received an intraarticular injection of sodium hyaluronan (HA-treated group) or intraarticular injection of MSCs suspended in sodium hyaluronan (HA + MSC – treated group). Transverse sections of the middle medial condyle from HA-treated goats (n=3, left panels) and from HA+ MSC treated goats (n=6, center and right panels). The arrows point to osteophytes.

Figure 6. Macroscopic appearance of tibial plateau of animals treated with allogeneic cells suspended in a solution of sodium hyaluronan either 1 or 6 weeks following complete medial meniscectomy. Control animals were treated by injection with sodium hyaluronan only. In the treated groups the neomeniscal tissue was detached from the tibial plateau and appeared to provide a bearing surface.

The invention now will be described with respect to the following examples; however, the scope of the present invention is not intended to be limited thereby.

EXAMPLE 1

A total of 12 castrated male Western Cross goats were obtained that were confirmed to be negative for Q fever, brucellosis, and Caprine Arthritis Encephalitis. The goats were randomized into 4 groups that were not different from each other by age or weight. All goats underwent a bone marrow aspiration to obtain mesenchymal stem cells (MSCs) and surgery to create instability in one knee for the development of experimental osteoarthritis. Goats were subjected either to resection of the ACL (n=6) or to total medial meniscectomy (n=6). After a 2 week recovery period, the goats were exercised 5 days each week for 12 weeks. Autologous green fluorescent protein (GFP)-transduced mesenchymal stem cells then were introduced into both operated and contralateral control joints. All goats in each group received injections of 5 ml of a 1×10^6 cell/ml suspension with (n=3) or without (n=3) high molecular weight hyaluronan (4 mg/ml). The joints were examined upon necropsy after 7 days. In every case, GFP-transduced cells were detected in the synovial fluid and synovial fluid lavage, and were collected from the synovial fluid in a viable state and could be expanded in culture. Fluorescent microscopy revealed that the added cells had colonized and integrated with surface layers of soft tissue within the joint, including meniscus. These observations demonstrated that mesenchymal stem cells can be delivered successfully to an osteoarthritic joint by direct

injection, that the cells are retained within the joint, colonize soft tissue surfaces, and can be recovered in a viable form after 1 week.

EXAMPLE 2

A total of 24 castrated male Western Cross goats were obtained that were confirmed to be negative for Q fever, brucellosis, and Caprine Arthritis Encephalitis. The goats were randomized into 4 groups that were not different from each other by age. All goats underwent a bone marrow aspiration to obtain mesenchymal stem cells (MSCs) and surgery to create instability in one knee for the development of experimental osteoarthritis. The groups were shown in Table 1.

Table 1			
Group	n	Cell injection	Sacrifice
1	3	Vehicle only (5ml) 6 weeks post-op.	12 weeks post- op.
2	6	GFP transduced MSCs & vehicle 6 weeks post-op.	12 weeks post- op.
3	6	Vehicle only (5ml) 6 weeks post-op.	26 weeks post- op.
4	9	GFP- transduced MSCs & vehicle 6 weeks post-op.	26 weeks post- op.

Groups 1 and 2 were not significantly different with respect to weight (Student's t-test, $p=0.68$) (Table 2); however, Group 4 was heavier than the corresponding control group (Group 3) (t-test, $p=0.001$). Goats were group-housed and fed a commercial ruminant diet of grain feed and hay.

The weight of all goats, at surgery to destabilize one stifle, at injection of mesenchymal stem cells, and at sacrifice is given in Table 2 below.

Table 2

Ear tag No.	Osiris Animal No.	Group	Weight at Surgery (kg)	Weight at Injection (kg)	Weight at Sacrifice (kg)
350	G102	Vehicle alone/12 wk sacrifice	93.2	81.8	92.7
394	G127	Vehicle alone/12 wk sacrifice	82.3	67.7	76.4
390	G143	Vehicle alone/12 wk sacrifice	70.0	59.6	66.4
Mean			81.8	69.7	78.5
SD			11.6	11.2	13.3
367	G151	Vehicle + cells/12 wk sacrifice	86.8	76.8	84.1
379	G154	Vehicle + cells/12 wk sacrifice	79.6	70.0	70.5
329	G163	Vehicle + cells/12 wk sacrifice	70.9	68.2	68.6
336	G164	Vehicle + cells/12 wk sacrifice	75.0	65.5	64.1
342	G165	Vehicle + cells/12 wk sacrifice	89.1	81.4	84.1
352	G166	Vehicle + cells/12 wk sacrifice	73.6	66.8	73.2
Mean			79.2	71.5	74.1
SD			7.4	6.3	8.3
324	G144	Vehicle alone/26 wk sacrifice	80.0	67.3	90.9
355	G152	Vehicle alone/26 wk sacrifice	84.1	64.6	80.0
319	G153	Vehicle alone/26 wk sacrifice	85.5	65.0	81.4
302	G137	Vehicle alone/26 wk sacrifice	80.5	67.7	80.5
338	G139	Vehicle alone/26 wk sacrifice	85.0	72.7	94.1
387	G094	Vehicle alone/26 wk sacrifice	78.2	69.6	84.1
Mean			82.2	67.8	85.2
SD			3.0	3.0	5.9
326	G112	Vehicle + cells/26 wk sacrifice	97.7	79.1	97.3
395	G114	Vehicle + cells/26 wk sacrifice	111.8	88.6	118.6
363	G120	Vehicle + cells/26 wk sacrifice	90.9	76.4	83.2
392	G122	Vehicle + cells/26 wk sacrifice	100.0	80.5	93.6
327	G131	Vehicle + cells/26 wk sacrifice	90.9	76.4	87.7
332	G141	Vehicle + cells/26 wk sacrifice	110.9	89.1	106.4
389	G150	Vehicle + cells/26 wk sacrifice	79.1	64.1	80.9
378	G167	Vehicle + cells/26 wk sacrifice	72.7	66.4	83.6
391	G168	Vehicle + cells/26 wk sacrifice	81.8	68.6	90.9
Mean			92.9	76.6	93.6
SD			13.6	9.0	12.3

At least two weeks prior to surgery, marrow was aspirated from the iliac crest of each goat and mesenchymal stem cells were isolated and cultured from the aspirates using the following procedure. Marrow was added to Complete Human MSC (hMSC) Medium (low-glucose DMEM containing 10% fetal bovine serum from selected lots, and Penicillin-Streptomycin at 10 mL per liter) and centrifuged to pellet the cells and remove the fat layer. The cells were washed with medium and plated on culture dishes at 100,000-400,000 cells/cm². All preparations were cultured

at 37°C in a humidified atmosphere containing 5% CO₂. Non-adherent cells were removed 3-5 days after plating at the time of the first medium change, and the medium was changed twice weekly thereafter. When culture dishes became almost confluent, cells were detached with 0.05% (w/v) trypsin containing 1 mM EDTA for 5 min at 37°C. For subculturing, MSCs were plated in T-185 flasks at 0.5-1.0x10⁶ cells per flask in 35 mL Complete hMSC Medium. MSCs not immediately used were cryopreserved by freezing in MSC Freezing Medium (40 ml of Complete MSC Medium, 5 ml of FBS, and 5 ml of DMSO).

Human MSCs may be isolated and cultured according to the method disclosed in US 5,486,359. Human MSCs also may be purchased from BioWhittaker (Walkersville, MD). The use of allogeneic MSCs is discussed in PCT Application No. PCT/US99/05351.

Instability of one stifle in each goat was created by surgical resection of the ACL and medial meniscectomy. On the day prior to surgery, feed was removed and just prior to surgery the goats were anesthetized with torbutrol (pre-analgesic) and a ketamine and diazepam cocktail (for induction). One hind limb was clipped from tarsus to the level of the coxofemoral joint and cleaned in an aseptic manner. The animal was transported to the operating room and anesthetized using isofluorane where a final sterile preparation was performed using a hanging leg technique. The leg was draped using towels and the distal foot wrapped in sterile towels and vetwrap. A lateral arthrotomy was performed and the anterior (cranial) cruciate ligament was excised from its attachment on the medial aspect of the lateral femoral condyle using a #11 blade. This proximal attachment was brought forward (anterior) and the entire cruciate ligament was excised from its tibial attachment. The caudal horn of the meniscus was grasped with hemostat and its axial (lateral) attachment was excised from its tibial attachment. Working from caudal to lateral, then cranial, the meniscus was excised from attachments until it was completely removed. The stifle was moved in a drawer test to assure that the entire cruciate ligament had been excised. The

joint capsule was closed using absorbable synthetic suture material (examples include Vicryl, PSD, Dexon, Maxon, etc.) in a simple continuous or cruciate pattern. The lateral fascia was closed using 0 or 2-0 absorbable synthetic suture material in a continuous pattern. The subcutaneous tissues were closed using 2-0 absorbable synthetic suture material in a subcuticular pattern. The skin was closed using skin staples.

Analgesics were given twice a day for three days, post-operatively. The incision was monitored for signs of infection, including redness, exudate, and excessive swelling. The skin staples/sutures were removed in two weeks. After a recovery period of two weeks, all animals were exercised for five days a week until sacrifice. The exercise regimen consisted of a run approximately 90 m in length.

Preparation of Transduced MSCs for Injection into the Knee Joint

The plasmid pOT24, which includes a polynucleotide sequence encoding GFP protein, was transfected into the GP+E86 packaging cell line, and virus was produced by the modified GP+E86 cells. This virus then was transduced into the PG13 packaging cell line, and virus was produced by the modified PG13 cells.

MSCs, cryopreserved at the end of primary culture, were thawed and transduced with retrovirus produced from the PG13 (mouse 3T3-based) packaging cell line containing a gibbon-ape envelope (Coffin *et al*, Retroviruses, Cold Spring Harbor Laboratory Press, Cold Spring Harbor, N.Y., pgs. 71-119, 1997). The virus carried the sequence for the enhanced green fluorescent protein of the jellyfish Aequorea victoria. The standard transduction was performed as follows: goat mesenchymal stem cells were cultured at 37°C in 5% CO₂ in air overnight in T80 flasks after which the culture medium in each flask was replaced with 15 mL of transduction cocktail for centrifugal transduction, after which 2 mL of fresh medium was added and the incubation continued. Centrifugal transduction was performed as follows: culture medium in each flask was replaced with 15 mL of

transduction cocktail and centrifuged in a Beckman GS-6R centrifuge using flask carriers at different centrifugal forces and duration at 32°C. Following centrifugation, 15 mL of fresh medium was added to each flask. A second transduction protocol was performed the following day. Cells were selected in G418 at a concentration of 1.0 mg/mL and maintained in culture. After G418 selection the transduced MSCs were expanded to the end of passage 2 (P2) culture, and trypsinized and frozen until required for injection. Transduction efficiency was determined using flow cytometry prior to cryopreservation.

Vials containing the cryopreserved transduced goat MSCs were thawed rapidly at 37°C and added to 40 ml of hMSC Complete Medium. The cells were centrifuged for 5 min at 1500 rpm and 20°C and resuspended in 5 ml PBS. 50 µl cell suspension was removed for determination of viable cell count using Trypan Blue. A total of 10×10^6 cells were washed with 20 ml PBS twice and resuspended in 5 ml of 4 mg/ml Hyalartin V (Pharmacia) using a 12-ml syringe with an 18G needle attached. The cell suspension was aspirated into the syringe for injection into the goat knee and 1-ml PBS added to the tube for washing.

Injection of Transduced Goat MSCs into the Goat Stifle

The goats were weighed and blood was collected to obtain serum. The knee area was shaved and the goats were anesthetized and intubated. After acquiring cranial to caudal and lateral radiographs of both knees, the goat was placed in dorsal recumbency with the knee to be injected held up. The area around the knee was sterilized and the knee was flexed and extended 20 times to circulate synovial fluid. With the knee placed in 70-90° flexion, as much fluid as possible was aspirated from the joint and retained for analysis. With the knee in the same position, 10-20 ml PBS was injected into the joint laterally. An 18G needle was inserted just proximal to the meniscus and posterior to the lateral edge of the patellar ligament, through the triangle formed by the epicondyle of the femur, the meniscal/tibial plateau and the notch formed by their junction. After flexing and extending 20 times

the lavage was aspirated from the joint and retained. A three-way stopcock with an 18G needle attached was inserted into the triangle described above on the medial side of the joint, just medial to the patellar ligament. With the stopcock in the open position, the syringe containing the cell suspension prepared as described above was attached to the stopcock and the cell suspension injected into the joint capsule. Any suspension remaining in the stopcock was washed with 1ml PBS. The joint was flexed and extended 20 times and the goat was maintained in this position for at least 10 min before recovery and transfer to the holding pen.

Goat Necropsy and Tissue Collection

Group 1 and 2 goats were sacrificed six weeks after injection of transduced cells into the joint. The popliteal and inguinal lymph nodes were collected from both operated and contralateral control limbs before disarticulation at the hip. Radiographs were taken and synovial fluid was collected without lavage and also after a 10 ml PBS lavage. After aspirating the lavage the joint was dissected and the following tissues collected: joint/synovial capsule lining, fat pad, extensor digitorum longus tendon, posterior cruciate ligament and lateral meniscus. Any repair medial meniscal tissue was also collected.

After dissection, 13 areas of cartilage on both the operated and contralateral control joints and both joints of control animals were graded visually using the grading system described in Table 3 below.

Table 3

Score	Description
< 0.5	Within normal limits.
0.5	Minor roughness.
1.0	Chondromalacia evident but not severe.
1.5	Erosion of cartilage with fibrillation. Severe chondromalacia.

2.0	Defined lesion. No exposure of subchondral bone.
2.5	Exposure of subchondral bone. Advanced lesion.
3.0	Complete degradation of cartilage.

The selected areas were located on the protected and unprotected sections of the medial and lateral tibial plateaus, the anterior, middle and posterior sections of the medial condyle, the middle and posterior sections of the lateral condyle, the lateral, central and medial sections of the trochlear ridge and on the patella. Using a scalpel, cartilage samples from the middle and lateral medial condyles, and from the unprotected area of the medial and lateral tibial plateaus were obtained. Portions of all tissues collected were snap frozen for molecular analysis and fixed in formalin for histological analysis. The joints also were fixed in formalin. All joints were photographed prior to fixation and photographed and re-examined after fixation to confirm grading scores and to note the presence of osteophytes. The distance between the medial and lateral trochlear ridges was measured and expressed as the Trochlear Distance (TRD). Segments of the middle and lateral medial condyles, and the unprotected area of the medial and lateral tibial plateaus were cut using a saw and both decalcified and embedded in paraffin for histological analysis or embedded in methylmethacrylate without decalcification. Some contralateral joints were treated in the same manner as the operated joint and evaluated as control tissues.

Radiography

Radiography was performed prior to initial surgery, at injection, and at sacrifice.

Results and Discussion

At 3-month sacrifice, all operated joints (Groups 1 and 2, Vehicle only, and + Cells) were fibrotic and effused. Synovial fluid volumes as an indication of the extent of the effusion, cartilage score, and the TRD as an

indication of subchondral changes or osteophyte broadening of the trochlear groove are given in Table 4 below.

Table 4

Goat ID	Group	Effusion (Syn. Fluid Volume ml)	TRD (% increase over control joint)	Cartilage Score on Middle Medial Condyle (Scale 0-3)	Meniscal-Like Structures
G102	Vehicle	8.6	19.7	2.0	No visible repair of the medial meniscus (MM).
G127	Vehicle	3.5	14.1	2.0	Anterior fibrous MM repair tissue sampled and fixed.
G143	Vehicle	6.0	24.4	2.0	Anterior fibrous MM repair tissue sampled and fixed.
G151	+ Cells	4.0	11.5	2.0 (Small Lesion)	Vascularized meniscus-like mass found over the unprotected area of the medial tibial plateau. Opaque, glistening.
G154	+ Cells	1.4	9.3	1.0	Anterior and posterior repair of medial meniscus. Posterior piece-opaque, glistening.
G163	+ Cells	6.5	2.8	1.5	Anterior and posterior repair of medial meniscus. Posterior piece-opaque, glistening.
G164	+ Cells	7.0	3.2	2.0	Anterior and posterior repair of medial meniscus. Posterior piece-opaque, glistening but small and not organized.
G165	+ Cells	10.5	20.5	1.0	Meniscal-like material on the protected medial tibial plateau, anterior and posterior. Laying on top of bony,

					calcified mass on the posterior medial tibial plateau.
G166	+ Cells	10.0	18.6	2.5 (3.0)	Anterior and posterior repair of medial meniscus. Posterior piece-opaque, glistening but small and not organized.

All operated joints showed osteophyte formation.

In four of the six knees that were treated with MSCs the amount of osteophyte formation was lower. Osteophyte formation at other sites on the joint in these goats also was lower when compared to knees exposed to hyaluronan alone. In all cases there was severe osteophyte formation on the posterior medial tibial plateau; however, the newly formed surface in the knees exposed to MSCs seemed to be smoother and hematoma was noted at this site in the case of two of the three vehicle-only goats. In the case of G165 (MSCs and vehicle) the osteophyte manifested itself as a mass of hard, calcified tissue (31.2mm x 41.29mm x 23.65mm) topped by a meniscal-like structure. All contralateral joints were normal in appearance and showed no effusion at sacrifice.

In all six '+MSC' goats there was tissue with the appearance of "immature meniscus" covering some of the exposed part of the medial tibial plateau, and in 3 cases this tissue was organized. Figures 1A, 1B, and 1C show the appearance and location of the repair tissue for G151, G154 and G163, respectively. In these cases the newly regenerated tissue occupied a slightly posterior location in the joint because of the altered mechanical environment. In the two cases where the tissue was most organized and not as posterior on the joint (G154 and G163), there appeared to be some protection of the cartilage on the middle medial condyle and less osteophyte formation on the femoral condyle and groove indicating less severe osteoarthritis. In the case of G151 there also seemed to be some protection with a much smaller lesion formed. In these cases, the degree of effusion

and the change in TRD were minimal (Table 4). Thus, the immature meniscal-like tissue was regenerated in an area that cushioned the opposing surfaces of the medial condyle and medial tibial plateau and protected the joint from developing osteoarthritis as a result of the altered mechanical loading in these joints.

In one case (G166) the repair tissue did not protect the articular surfaces, as it formed too posterior on the medial tibial plateau. Figure 2 shows the degree of protection afforded by the meniscal-like tissue in G151 and G154 (bottom panel). Cartilage damage was significantly less in these joints, which had been injected with MSCs, compared to that found in vehicle-only joints (Figure 2, top panel). Osteophyte formation on the medial aspect of the medial condyle also was significantly less in these MSC injected joints compared to 'Vehicle Only' goats (Fig. 2). Limited fibrous, poorly organized, meniscal repair was observed in 2 of 3 'Vehicle Only' goats on the anterior aspect of the joint. In neither case was the mass or degree of organization as significant as that observed in the '+Cells' group, and there was no apparent protection of the joint as indicated by the Cartilage Score (Table 4).

The above results show that autologous mesenchymal stem cells infused into arthritic stifles of goats, six weeks after combined medial meniscectomy and ACL resection, stimulated the production of meniscus-like tissue in the joints of 4 out of 6 goats sacrificed six weeks post infusion. No similar tissue was observed in the joints of 3 goats infused with carrier only.

In the joints in which the meniscus-like tissue was observed, the course of the progressive destruction of hyaline cartilage on the articular surface was slowed, based on gross scoring of the joint surface; i.e., the injection of mesenchymal stem cells prevented the rapid destruction of the joint cartilage. This effect was not observed in the carrier-only control joints. Other changes, joint effusion, and broadening, also were decreased in the MSC-infused group, which is consistent with the protective effect of the mesenchymal stem cells treatment. These observations show that

mesenchymal stem cells, when injected into arthritic joints in the goat stifle, are retained in the joint for a sufficient period to have a therapeutic effect. In the results summarized here, injected mesenchymal stem cells stabilized the joint and protected the articular surfaces against the progressive degeneration observed in control joints.

In 4 out of 6 goats at 3 months and in 7 out of 9 goats at 6 months, the generated meniscal-like tissue was somewhat organized with a hyaline-like appearance. (Figure 3C.) No similar tissue was observed in the joints of the 3-month control goats infused with HA alone; however, thin synovial proliferation was noted in the 6-month control joints (Figure 3A). This tissue was found posterior to the weight-bearing area of the destabilized osteoarthritic joint.

In those joints where organized meniscal-like tissue was observed, the progressive destruction of cartilage on the articular surface was slowed, based on gross scoring of the joint surfaces. Figure 3B shows the appearance of the medial condyle of a 6-month control goat with complete degradation of articular cartilage across the entire surface and repopulation of the area with osteophyte. Protection of this surface was noted in test joints exposed to MSCs (Figure 3D). This effect was not observed in the vehicle only, control joints. Other changes such as joint effusion, osteophyte formation on the femoral condyle and joint broadening also were reduced, consistent with the protective effect of the MSC treatment.

Examination of the organized meniscal neotissue at 3 months by fluorescence microscopy indicated the presence of GFP-positive cells at the surface of the tissue (Figures 4B and 4C). Immunohistochemical staining of the posterior meniscal-like tissue induced a dense, cellular Type I collagen-positive, fibrous network (not shown) with small areas of more rounded cells that were Type II collagen-positive (Figures 4D through 4F).

For the 6-month animals, the extent of damage, based on cartilage surface scores, is greater in the control goats than those that received the mesenchymal stem cells, as shown in Table 5.

Table 5

Eartag #	Goat #	Weight (Kg)	Group	Middle Medial Condyle			Synovial Proliferatio n (pinkish)	Whitish Hyaline-like
				Lesion Size (mm)	Cartilage Score	Note		
324	G144	90.91	Vehicle	20.9x8.9	3.5	Osteophyte in lesion		Yes, attached to MTP
355	G152	80.00	Vehicle	18.9x10.7	3.5	Osteophyte in lesion	Yes	
319	G153	81.36	Vehicle	27.9x14.6	3.5	Osteophyte in lesion	Yes	
302	G137	80.45	Vehicle	15.6x2.6	3.5	Osteophyte in lesion	Yes	
338	G139	94.09	Vehicle	22.5x11.5	1.5			Small
387	G094	84.09	Vehicle	17.7x11	3.5	Osteophyte in lesion	Yes	
Mean/S D					3.17	0.82		
326	G112	97.27	Cells	22.7x11.3	3.5	Osteophyte in lesion		Yes
395	G114	118.64	Cells	17.5x12.3	2.5		Yes	
363	G120	83.18	Cells	12.3x7.7	1			Yes

392	G122	93.64	Cells	25.4x11.3	2.5		V. Small
327	G131	87.73	Cells	14.5x10.4	2		Yes
332	G141	106.36	Cells	24.9x12	2		Small
389	G150	80.91	Cells	11.5x4.5	1.5		Yes
378	G167	83.64	Cells	10x6	1		Yes
391	G168	90.91	Cells	15.4x8.9	2		Yes
Mean/S D					2.00	0.79	

One application of the discovery is the reduction of pain by way of meniscal tissue regeneration between opposing bone or osteochondral surfaces.

Another application of the above results is to forestall or eliminate the need for joint replacement. Still another application is the reduction of inflammation in a damaged or diseased joint, thus leading to the reduction of pain and to the restoration of function of the joint.

EXAMPLE 3

This example describes the histological analysis of the medial middle condyle of 3-month goats that received intraarticular injection of sodium hyaluronan or intraarticular injection of MSCs suspended in sodium hyaluronan (HA+MSC treated group). Transverse sections of the middle medial condyle from HA-treated goats (n=3, left panels) and from HA+MSC treated goats (n=6, center and right panels) are shown in Figure 5.

The distal femur taken from the knee joint of treated and control animals was examined histologically. Transverse sections of the middle medial condyle from all operated joints from goats sacrificed at 3 months are shown. Sections from the contralateral joints of these animals were all histologically normal.

In the three HA-treated joints several structural changes were evident. These included (1) thickening of the subchondral bone plate, (2) reorganization of trabecular bone, (3) formation of medial osteophytes, and (4) fibrillation of the cartilage layer.

Osteophytes were particularly prominent in the control group (Figure 5, left panel) and these are marked with an arrow. In the treated group, there was significantly less osteophyte formation associated with those joints where there was evidence of meniscal regeneration (Figure 5, middle panel) and the condyles had a more symmetrical appearance, suggesting that they may have been less exposed to abnormal mechanical forces. The medial

condyles from 2 of the 6 treated animals showed evidence of significant osteophyte formation (Figure 5, right panel, marked with arrow). In these joints there was less evidence of formation of neomeniscal tissue.

Lesions in the articular layer were pronounced in the HA-treated group and can be seen as deep fissures (Figure 5, left panel, top) or as erosion with loss of matrix staining (Figure 5, left panel, bottom). In 4 of the 6 treated animals the cartilage layer was less damaged (Figure 5, middle panel), although there was loss of surface staining (Figure 5, middle panel, second from top) and some superficial fibrillation (Figure 5, middle panel, third from top). Again, in 2 of the 6 treated animals there was significant damage to the cartilage including fissuring (Figure 5, right panel, top) and erosion (Figure 5, right panel, bottom), suggesting that there was little regeneration in these joints.

In the bone area immediately beneath the cartilage surface (the subchondral plate) there were some changes evident. In the untreated group (Figure 5, left panel) there was evidence of plate thickening, as seen by more intense staining. This can be seen by comparing the left panel, top image with the center panel, top image, for instance, where the differences in plate thickening are evident. In addition there were changes within the trabecular bone suggesting that the trabeculae were thicker and closer together in the untreated group (Figure 5, left panel) compared to the treated group (Figure 5, center and right panels). In 2 out of 6 animals in the treated group there were substantial bony changes (Figure 5, right panel). As mentioned previously these animals had less neomeniscal tissue formation compared to the others.

EXAMPLE 4

Introduction

The purpose of this experiment was to demonstrate the effect of administration of MSCs derived from an unmatched donor in a model of knee injury in the goat. In this case, injury to the stifle joint was created by complete medial meniscectomy without ACL resection, a procedure that has

been shown to cause degenerative changes in the joint similar to osteoarthritis. No immunosuppressive therapy was given.

Methods

Study Design The animals used in the study were castrated male Western cross goats (n=20) and were confirmed to be free of Q fever, brucellosis, and Caprine Arthritis Encephalitis. These were randomized into 4 groups that did not differ by age. Total unilateral medial meniscectomy was carried out and, after a 2-week recovery period, the animals were subjected to an imposed exercise regimen. The operated joint was treated by injection of a suspension of 10^7 allogeneic MSCs in 5 ml of sodium hyaluronan, (4mg/ml) either 1 or 6 weeks after the surgical procedure. The three preparations of allogeneic donor cells were randomly distributed among the recipient animals. Control animals received 5 ml sodium hyaluronan without cells. The study design is summarized in Table 6.

Table 6. Study design for the evaluation of allogeneic MSCs in the treatment of knee injury resulting from complete medial meniscectomy (MMX)

Group	n	Surgical Procedure (unilat.)	Injection	Time of Injection (Wks)	Time to Sacrifice (Mo)
1	5	MMX	HA	1	3
2	5	MMX	HA	6	3
3	5	MMX	HA + MSC	1	3
4	5	MMX	HA + MSC	6	3

The exercise regimen began two weeks after injection and was maintained until sacrifice at 12 weeks following the surgical procedure.

Cranial to caudal and lateral radiographs of both stifles were taken prior to the initial surgery, and at sacrifice.

Preparation of Cells Vials containing the cryopreserved transduced allogeneic goat MSCs were thawed at 37°C and washed with hMSC media. The cells were centrifuged for 5 min at 1500 rpm and 20°C and resuspended in 10 ml PBS. 50 µl cell suspension was removed for determination of viable cell count using Trypan Blue. After a second PBS wash (20 ml), 10×10^6 cells were pelleted in a 50 ml sterile tube and resuspended in 5 ml Hyalartin V (4 mg/ml) using a 12-ml syringe with an 18 ga. needle.

Injection Prior to injection of cells into the operated knee joint, goats were weighed and a blood sample was collected to obtain serum. The area around the knee was sterilized and placed in 70-90 degrees of flexion and flexed and extended 20 times to circulate synovial fluid throughout the articular space. As much fluid as possible was aspirated from the proximal trochlear groove. An 18-ga. needle was inserted posterior to the medial edge of the patellar ligament, through the triangle formed by the epicondyle of the femur, the meniscal/tibial plateau and the notch formed by their junction. A syringe containing the cell suspension was attached to the needle and the cell suspension injected into the joint capsule. The joint was flexed and extended 20 times and the goat was maintained in the prone position for approximately 10 minutes as anesthesia was removed. The animals were taken to a holding pen when there was evidence of recovery and normal breathing. The goats were then returned to free range.

Exercise The exercise regimen consisted of 12 runs on a circular track of outside circumference of 28.6 m and inside circumference of 16.3 m. This was carried out once a day, five days per week.

Tissue Collection The operated and contralateral joints were harvested by disarticulation at the hip, photographed and evaluated for macroscopic changes. The joints were then fixed in formalin and were photographed and re-examined after fixation to confirm grading scores and to note the presence of osteophytes.

Results

Gross evaluation of joints on sacrifice showed the presence of repair tissue associated with the posterior medial compartment in joints treated with allogeneic MSCs (Figure 6). This repair tissue appeared to be hyaline in nature and detached from the tibial plateau so that a bearing surface was established. Control (sodium hyaluronan only-treated) animals had evidence of synovial proliferation of this site, which was generally attached to the proximal tibia with minimal extension into the articulating surfaces.

Conclusion

These observations suggest that treatment of the meniscectomized knee by direct injection of a suspension of allogeneic MSCs results in the rapid organization of a neomeniscal tissue and the potential for chondroprotection. Direct injection of allogeneic MSCs to the joint space may therefore be applied in the treatment of joints damaged, for example, as a result of meniscal injury.

The disclosures of all patents, publications (including published patent applications), and database accession numbers are incorporated herein by reference to the same extent as if each patent, publication, and database

accession number were specifically and individually incorporated by reference.

It is to be understood, however, that the scope of the present invention is not to be limited to the specific embodiments described above. The invention may be practiced other than as particularly described and still be within the scope of the accompanying claims.

WHAT IS CLAIMED IS:

1. A method of repairing a joint in an animal, comprising:
administering to said joint mesenchymal stem cells.
2. The method of Claim 1 wherein said mesenchymal stem cells are administered to said joint in conjunction with an acceptable pharmaceutical carrier.
3. The method of Claim 2 wherein said pharmaceutical carrier is hyaluronan.
4. The method of Claim 1 wherein said joint is selected from the group consisting of knee, hip, shoulder, ankle, wrist, elbow, tarsal and metatarsal joints, spine and carpal and metacarpal joints.
5. The method of Claim 1 wherein said mesenchymal stem cells are autologous to the recipient.
6. The method of Claim 1 wherein said mesenchymal stem cells are allogeneic to the recipient.
7. A method of treating osteoarthritis in an animal, comprising:
injecting into a joint mesenchymal stem cells in conjunction with an acceptable pharmaceutical carrier.
8. The method of Claim 7 wherein said carrier is hyaluronan.
9. The method of Claim 7 wherein said joint is selected from the group consisting of knee, hip, shoulder, ankle, wrist, elbow, tarsal and metatarsal joints, spine, carpal and metacarpal joints, and the temporal mandibular joint.
10. The method of Claim 7 wherein said mesenchymal stem cells are autologous to the recipient.
11. The method of Claim 7 wherein said mesenchymal stem cells are allogeneic to the recipient.
12. A method of reducing inflammation in a joint in an animal, comprising:
administering to said joint mesenchymal stem cells.
13. The method of Claim 12 wherein said mesenchymal stem cells are administered in conjunction with an acceptable pharmaceutical carrier.
14. The method of Claim 13 wherein said acceptable pharmaceutical carrier is hyaluronan.

15. The method of Claim 12 wherein said joint is selected from the group consisting of knee, hip, shoulder, ankle, wrist, elbow, tarsal and metatarsal joints, spine, carpal and metacarpal joints, and the temporal mandibular joint.

16. The method of Claim 12 wherein said mesenchymal stem cells are autologous to the recipient.

17. The method of Claim 12 wherein said mesenchymal stem cells are allogeneic to the recipient.

18. A method of regenerating meniscal tissue in a joint in an animal, comprising:

administering to said joint mesenchymal stem cells

19. The method of Claim 18 wherein said mesenchymal stem cells are administered to said joint in conjunction with an acceptable pharmaceutical carrier.

20. The method of Claim 19 wherein said administration is by injection to the joint space of said joint.

21. The method of Claim 19 wherein said pharmaceutical carrier is hyaluronan.

22. The method of Claim 18 wherein said joint is selected from the group consisting of knee, hip, shoulder, ankle, wrist, elbow, tarsal and metatarsal joints, and carpal, metacarpal joints, and the temporal mandibular joint.

23. The method of Claim 18 wherein said mesenchymal stem cells are autologous to the recipient.

24. The method of Claim 18 wherein said mesenchymal stem cells are allogeneic to the recipient.

25. A method of stabilizing an injured joint in an animal, comprising:
administering to said joint mesenchymal stem cells.

26. A method of protecting cartilage in a joint in an animal, comprising:
administering mesenchymal stem cells to said joint.

27. The method of Claim 26 wherein said mesenchymal stem cells are administered to said joint in conjunction with an acceptable pharmaceutical carrier.

28. A method of reducing joint pain in an animal, comprising:
administering mesenchymal stem cells to said joint., whereby
said mesenchymal stem cells differentiate into meniscal tissue.
29. The method of Claim 28 wherein said mesenchymal stem cells
are administered to said joint in conjunction with an acceptable
pharmaceutical carrier.
30. A method of preventing or reducing subchondral bone sclerosis
in a joint, comprising:
administering mesenchymal stem cells to said joint.
31. A method of preventing or reducing the formation of
osteophytes in a joint, comprising:
administering mesenchymal stem cells to said joint.
32. A method of repairing meniscal damage in a joint, comprising:
administering to said joint mesenchymal stem cells in an
amount effective to repair said meniscal damage in said joint.

Chondroprotective Repair Meniscus

FIG. 1A

A



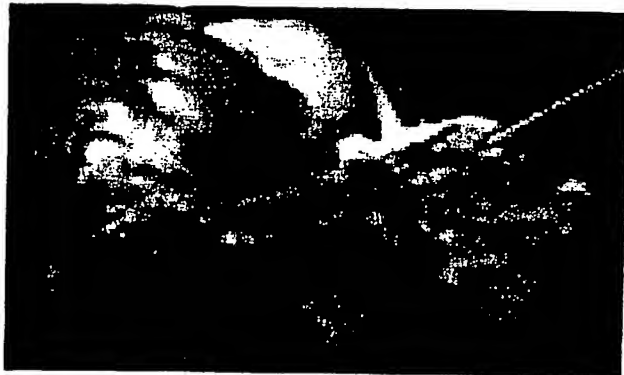

FIG. 1B

B



FIG. 1C

C



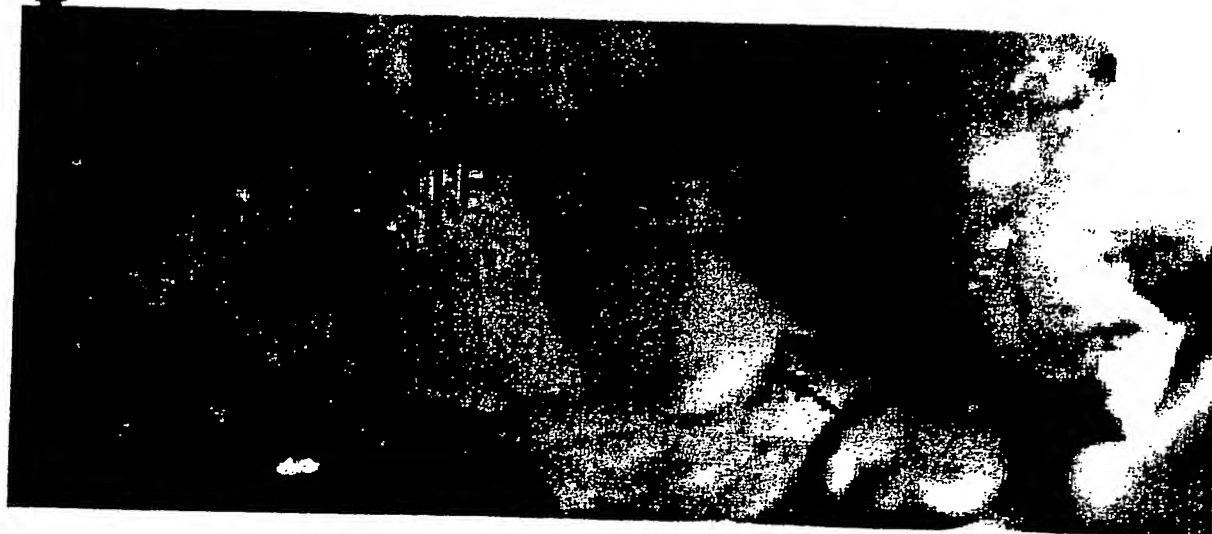

FIG. 2

Condylar Lesions/Control (-MSC Joints)



Condylar Lesions/Test (+MSC Joints)

Unprotected Condyle

Protected Condyles

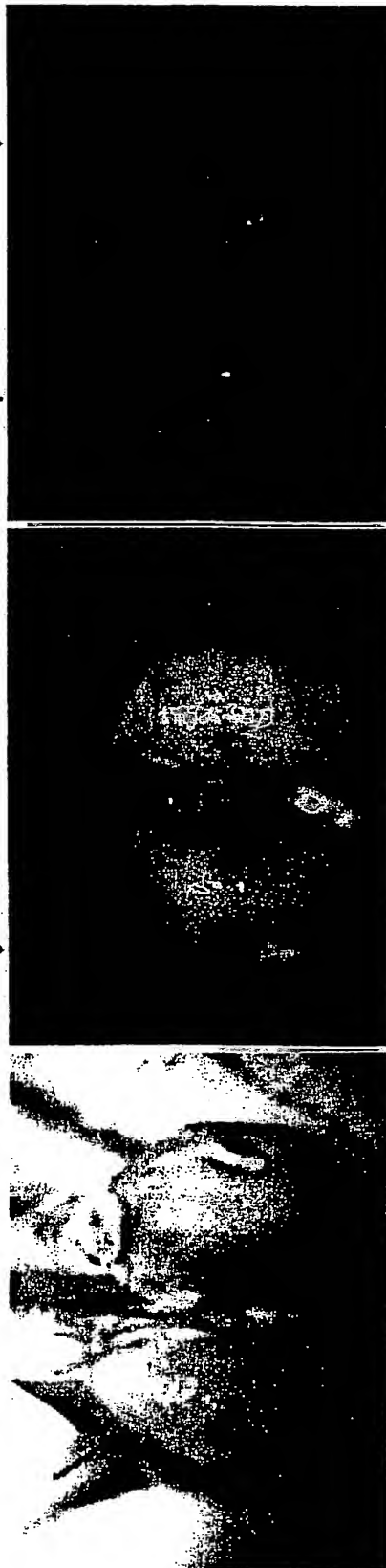

FIG. 3B



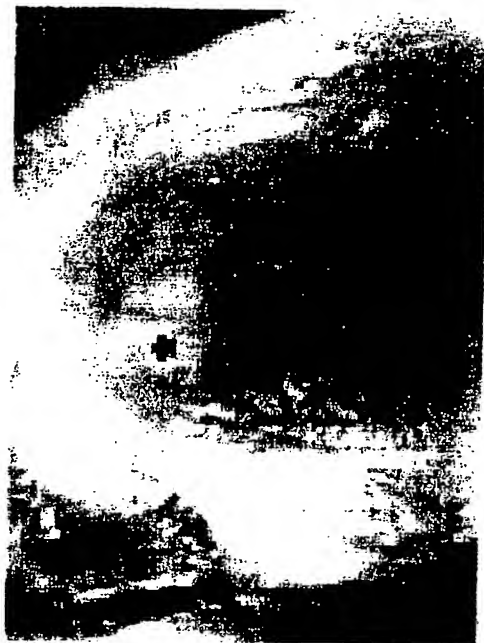

FIG. 3D



FIG. 3A

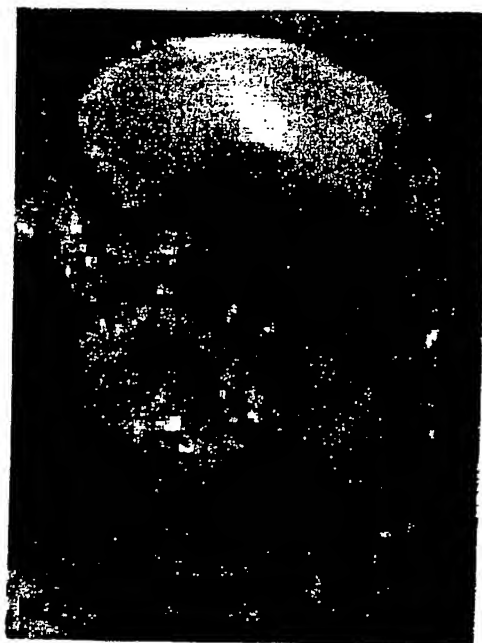

FIG. 3C

FIG. 4A FIG. 4B FIG. 4C

FIG. 4D FIG. 4E FIG. 4F

FIG. 5

FIG. 6

Treated



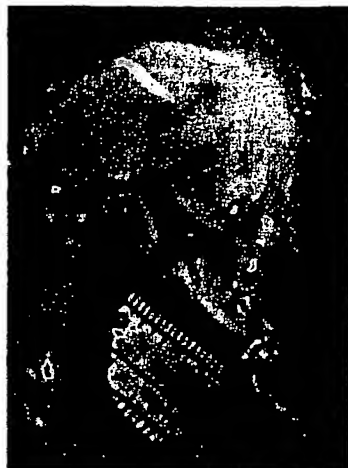

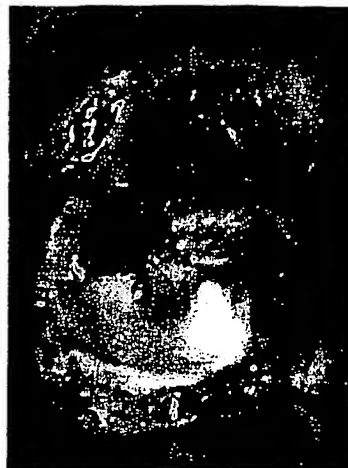

Control



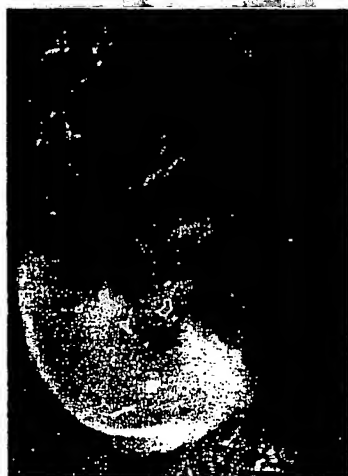

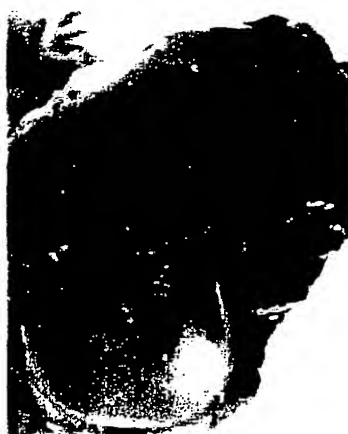

6 weeks

1 week

THIS PAGE LEFT BLANK

THIS PAGE LEFT BLANK

(19) World Intellectual Property Organization
International Bureau



(43) International Publication Date
1 November 2001 (01.11.2001)

PCT

(10) International Publication Number
WO 01/80865 A3

(51) International Patent Classification⁷: A61K 35/12, 35/28, A61P 19/02 // C12N 5/10

(74) Agents: LILLIE, Raymond et al.; Carella, Byrne, Bain, Gilfillan, Cecchi, Stewart & Olstein, 6 Becker Farm Road, Roseland, NJ 07068 (US).

(21) International Application Number: PCT/US01/13267

(22) International Filing Date: 24 April 2001 (24.04.2001)

(25) Filing Language: English

(26) Publication Language: English

(30) Priority Data:
60/199,549 25 April 2000 (25.04.2000) US
60/236,106 28 September 2000 (28.09.2000) US

(81) Designated States (*national*): AE, AG, AL, AM, AT, AU, AZ, BA, BB, BG, BR, BY, BZ, CA, CH, CN, CR, CU, CZ, DE, DK, DM, DZ, EE, ES, FI, GB, GI, GE, GH, GM, HR, HU, ID, IL, IN, IS, JP, KE, KG, KP, KR, KZ, LC, LK, LR, LS, LT, LU, LV, MA, MD, MG, MK, MN, MW, MX, MZ, NO, NZ, PL, PT, RO, RU, SD, SE, SG, SI, SK, SL, TJ, TM, TR, TT, TZ, UA, UG, UZ, VN, YU, ZA, ZW.

(84) Designated States (*regional*): ARIPO patent (GH, GM, KE, LS, MW, MZ, SD, SL, SZ, TZ, UG, ZW), Eurasian patent (AM, AZ, BY, KG, KZ, MD, RU, TJ, TM), European patent (AT, BE, CH, CY, DE, DK, ES, FI, FR, GB, GR, IE, IT, LU, MC, NL, PT, SE, TR), OAPI patent (BF, BJ, CF, CG, CI, CM, GA, GN, GW, ML, MR, NE, SN, TD, TG):

(71) Applicant: OSIRIS THERAPEUTICS, INC. [US/US];
2001 Aliceanna Street, Baltimore, MD 21231-2001 (US).

Published:

with international search report

(72) Inventors: BARRY, Francis, P.: 2510 Pickwick Road, Baltimore, MD 21207 (US). MURPHY, J., Mary: 2510 Pickwick Road, Baltimore, MD 21207 (US). DEANS, Robert: 9 Kilcolman Court #303, Timonium, MD 21093 (US). FINK, David, J.: 303 Wendover Road, Baltimore, MD 21218 (US). MOSELEY, Annemarie: 8607 Marburg Manor, Lutherville, MD 21093 (US).

(88) Date of publication of the international search report:
11 April 2002

For two-letter codes and other abbreviations, refer to the "Guidance Notes on Codes and Abbreviations" appearing at the beginning of each regular issue of the PCT Gazette.

(54) Title: JOINT REPAIR USING MESENCHYMAL STEM CELLS

(57) Abstract: A method of repairing and/or stabilizing a joint by administering mesenchymal stem cells to the joint. Such a method provides for the regeneration of cartilaginous tissue in the joint, including meniscal tissue.

WO 01/80865 A3

INTERNATIONAL SEARCH REPORT

International Application No

PC1/US 01/13267

A. CLASSIFICATION OF SUBJECT MATTER

IPC 7 A61K35/12 A61K35/28 A61P19/02 //C12N5/10

According to International Patent Classification (IPC) or to both national classification and IPC

B. FIELDS SEARCHED

Minimum documentation searched (classification system followed by classification symbols)

IPC 7 C12N

Documentation searched other than minimum documentation to the extent that such documents are included in the fields searched

Electronic data base consulted during the international search (name of data base and, where practical, search terms used)

BIOSIS, EPO-Internal, INSPEC, PAJ, WPI Data, MEDLINE, EMBASE, LIFESCIENCES

C. DOCUMENTS CONSIDERED TO BE RELEVANT

Category *	Citation of document, with indication, where appropriate, of the relevant passages	Relevant to claim No.
X	WO 98 51317 A (OSIRIS THERAPEUTICS) 19 November 1998 (1998-11-19) page 43 -page 47 ---	1-32
X	WO 99 02654 A (DEPUY ORTHOPAEDICS) 21 January 1999 (1999-01-21) page 32 -page 36 ---	1-32
X	WO 99 46366 A (OSIRIS THERAPEUTICS) 16 September 1999 (1999-09-16) page 35 -page 36 --- -/--	1-32

☒ Further documents are listed in the continuation of box C☒ Patent family members are listed in annex.

* Special categories of cited documents

A document defining the general state of the art which is not considered to be of particular relevance

E earlier document but published on or after the international filing date

L document which may throw doubts on priority claim(s) or which is cited to establish the publication date of another citation or other special reason (as specified)

O document referring to an oral disclosure, use, exhibition or other means

P document published prior to the international filing date but later than the priority date claimed

I later document published after the international filing date or priority date and not in conflict with the application but cited to understand the principle or theory underlying the invention

X document of particular relevance; the claimed invention cannot be considered novel or cannot be considered to involve an inventive step when the document is taken alone

Y document of particular relevance; the claimed invention cannot be considered to involve an inventive step when the document is combined with one or more other such documents, such combination being obvious to a person skilled in the art.

8 document member of the same patent family

Date of the actual completion of the international search

19 December 2001

Date of mailing of the international search report

16/01/2002

Name and mailing address of the ISA

European Patent Office, P.B. 5818 Patentlaan 2
NL - 2280 HV Rijswijk
Tel (+31-70) 340-2040, Tx 31 651 epo nl.
Fax: (+31-70) 340-3016

Authorized officer

Moreau, J

INTERNATIONAL SEARCH REPORT

International Application No

PCT/US 01/13267

C.(Continuation) DOCUMENTS CONSIDERED TO BE RELEVANT

Category	Citation of document, with indication, where appropriate, of the relevant passages	Relevant to claim No.
X	BARRY FRANK P ET AL: "Chondrogenic differentiation of mesenchymal stem cells on matrices of hyaluronan derivatives." INTERNATIONAL CONGRESS SERIES, no. 1196, 2000, pages 247-253, XP001042154 Symposium on New Frontiers in Medical Sciences: Redefining Hyaluronan; Padua, Italy; June 17-19, 1999, Redefining hyaluronan. 2000 Elsevier Science B.V. Sara Burgerhartstraat 25, 1000 AE, Amsterdam, Netherlands ISBN: 0-444-50357-9 the whole document	1-32
X	WALSH CHRISTOPHER J ET AL: "Meniscus regeneration in a rabbit partial meniscectomy model." TISSUE ENGINEERING, vol. 5, no. 4, August 1999 (1999-08), pages 327-337, XP001042152 ISSN: 1076-3279 the whole document	1-32

INTERNATIONAL SEARCH REPORT

Information on patent family members

International Application No

PC1/US 01/13267

Patent document cited in search report		Publication date		Patent family member(s)		Publication date
WO 9851317	A	19-11-1998	AU	7481098 A		08-12-1998
			EP	0989855 A1		05-04-2000
			WO	9851317 A1		19-11-1998
<hr/>						
WO 9902654	A	21-01-1999	US	6200606 B1		13-03-2001
			AU	8404098 A		08-02-1999
			EP	1007632 A1		14-06-2000
			WO	9902654 A1		21-01-1999
<hr/>						
WO 9946366	A	16-09-1999	AU	2904299 A		27-09-1999
			EP	1062321 A1		27-12-2000
			WO	9946366 A1		16-09-1999
<hr/>						

CORRECTED VERSION

(19) World Intellectual Property Organization
International Bureau



(43) International Publication Date
1 November 2001 (01.11.2001)

PCT

(10) International Publication Number
WO 01/080865 A3

(51) International Patent Classification⁷: **A61K 35/12**,
35/28, A61P 19/02 // C12N 5/10

(21) International Application Number: PCT/US01/13267

(22) International Filing Date: 24 April 2001 (24.04.2001)

(25) Filing Language: English

(26) Publication Language: English

(30) Priority Data:
60/199,549 25 April 2000 (25.04.2000) US
60/236,106 28 September 2000 (28.09.2000) US

(71) Applicant: **OSIRIS THERAPEUTICS, INC.** [US/US];
2001 Aliceanna Street, Baltimore, MD 21231-2001 (US).

(72) Inventors: **BARRY, Francis, P.**; 2510 Pickwick Road,
Baltimore, MD 21207 (US). **MURPHY, J., Mary**; 2510
Pickwick Road, Baltimore, MD 21207 (US). **DEANS,**
Robert; 9 Kilcolman Court #303, Timonium, MD 21093
(US). **FINK, David, J.**; 303 Wendover Road, Baltimore,
MD 21218 (US). **MOSELEY, Annemarie**; 8607 Marburg
Manor, Lutherville, MD 21093 (US).

(74) Agents: **LILLIE, Raymond** et al.; Carella, Byrne, Bain,
Gillfillan, Cecchi, Stewart & Olstein, 6 Becker Farm Road,
Roseland, NJ 07068 (US).

(81) Designated States (*national*): AE, AG, AL, AM, AT, AU,
AZ, BA, BB, BG, BR, BY, BZ, CA, CH, CN, CR, CU, CZ,
DE, DK, DM, DZ, EE, ES, FI, GB, GD, GE, GH, GM, HR,
HU, ID, IL, IN, IS, JP, KE, KG, KP, KR, KZ, LC, LK, LR,
LS, LT, LU, LV, MA, MD, MG, MK, MN, MW, MX, MZ,
NO, NZ, PL, PT, RO, RU, SD, SE, SG, SI, SK, SL, TJ, TM,
TR, TT, TZ, UA, UG, UZ, VN, YU, ZA, ZW.

(84) Designated States (*regional*): ARIPO patent (GH, GM,
KE, LS, MW, MZ, SD, SL, SZ, TZ, UG, ZW), Eurasian
patent (AM, AZ, BY, KG, KZ, MD, RU, TJ, TM), European
patent (AT, BE, CH, CY, DE, DK, ES, FI, FR, GB, GR, IE,
IT, LU, MC, NL, PT, SE, TR), OAPI patent (BF, BJ, CF,
CG, CI, CM, GA, GN, GW, ML, MR, NE, SN, TD, TG).

Published:

— with international search report

(88) Date of publication of the international search report:
11 April 2002

(48) Date of publication of this corrected version:
27 December 2002

(15) Information about Correction:
see PCT Gazette No. 52/2002 of 27 December 2002, Sec-
tion II

For two-letter codes and other abbreviations, refer to the "Guid-
ance Notes on Codes and Abbreviations" appearing at the begin-
ning of each regular issue of the PCT Gazette.

(54) Title: JOINT REPAIR USING MESENCHYMAL STEM CELLS

(57) Abstract: A method of repairing and/or stabilizing a joint by administering mesenchymal stem cells to the joint. Such a method provides for the regeneration of cartilaginous tissue in the joint, including meniscal tissue.

WO 01/080865 A3

JOINT REPAIR USING MESENCHYMAL STEM CELLS

This application is a continuation-in-part of provisional application Serial No. 60/236,106, filed September 28, 2000, and claims priority based on provisional application Serial Nos. 60/236,106, filed September 28, 2000 and 60/199,549, filed April 25, 2000, the contents of which are incorporated herein by reference in their entireties.

This invention relates to the repair of joints, which have been injured and/or been subjected to disorders such as osteoarthritis. More particularly, this invention relates to the repair of joints to preventing or reducing subchondral bone sclerosis in a joint, and to preventing damage to the articular cartilage in a joint, and to preventing or reducing the formation of osteophytes in a joint, by administering mesenchymal stem cells to a joint which is in need of repair.

Osteoarthritis is one of the most common diseases of the joint. There is radiological evidence of the disease in approximately 70% of individuals over 65 years, with a slightly higher incidence in females. In the age range of 45-65 years, the incidence approaches 30% of the population (American Academy of Orthopedic Surgeons, 1992). Osteoarthritis is a degenerative disease involving erosion of the articular surface at the ends of bones, leading ultimately to complete loss of the cartilage surface and exposure of the subchondral bone. These changes accompany the onset of severe symptoms including loss of motion, stiffness and joint pain. Articular cartilage, once damaged, does not demonstrate significant self-repair. What

little tissue repair occurs is typically fibrous in nature and is an inadequate functional true substitute for articular cartilage. A variety of methods have been investigated to enhance the healing of defects in articular cartilage, with varying degrees of success.

Although osteoarthritis is a major disease affecting a large proportion of the population, the causative factors are unknown. Knee injuries involving the meniscus or the anterior cruciate ligament (ACL) significantly increase the development of radiographic gonarthrosis. Meniscal injury alone results in a 20-fold increase in the risk of developing osteoarthritis. In patients that suffer injury to the ACL or other ligaments in combination with meniscus rupture, there is a very high likelihood that osteoarthritis of the knee will develop. (Gillquist and Messner, Sports Med., Vol. 27, pgs. 143-156 (1999)).

Medial or lateral meniscectomy or ACL resection have been used as a means of creating instability in the knee joints leading to the development of osteoarthritic lesions of large animals such as the sheep (Ghosh, et al., Clin. Orthop., Vol. 252, pgs. 101-113, 1990; Little, et al., J. Rheumatol., Vol. 11, pgs. 2199-2209, 1997) and dog (for review see Brandt, Ann. N.Y. Acad. Sci., Vol. 732, pgs. 199-205, 1994). These animals, however, differ from humans with respect to the structure of the articular cartilage layer and subchondral bone and also in the mechanical properties of the tissue. The adult goat has the advantage of being active and having a structural and tissue organization in the stifle joint that compares well with the human knee. There are few reports in the literature demonstrating the use of the goat as a model for human osteoarthritis. In an early study, involving 4 goats, transection of the anterior cruciate ligament resulted in focal defects on the condylar cartilage (Ho, et al., Invest. Radiol., Vol. 27, pgs. 84-90, 1992). In a more recent study, however, surgical transection of the cruciate ligament failed to produce osteoarthritic changes after 8 months in young, confined goats (Rorvik and Tiege, Acta. Vet. Scand., Vol. 37, pgs. 265-272, 1996).

In an effort to develop reproducible osteoarthritic lesions in the goat stifle, goats were subjected either to ACL resection, medial meniscectomy, or

a combination of both procedures. (Murphy, et al., Transactions of the 45th Meeting of the Orthopedic Research Society, Vol. 24, page 1035 (1999)). This study was conducted in collaboration with the Tufts University School of Veterinary Medicine. A full spectrum of osteoarthritic changes occurred in the stifles of these animals and the severity of the changes was dependant on the surgical procedure used. The mildest lesions occurred as a result of ACL resection and the most severe lesions occurred as a result of the combined procedure. Medial meniscectomy alone produced moderate lesions. ACL resection resulted in osteophyte formation and other subchondral changes and fibrillation of the cartilage surface primarily on the anterior medial condyle. Medial meniscectomy also induced osteophyte formation and other subchondral changes and cartilage lesions mainly confined to the middle medial condyle. These changes were more severe than those found as a result of ACL resection. Medial meniscectomy in combination with ACL resection resulted in advanced osteoarthritic changes to both hard and soft tissue in the goat stifle after 12 weeks. Cartilage on the unprotected medial tibial plateau also was affected although there is some degree of spontaneous osteoarthritis at this site. There was no repair of the ACL or the medial meniscus in these goats after 12 weeks although there was evident fibrosis as a result of medial meniscectomy. Development of a fibrous meniscal-like tissue was observed in one animal following a combination of ACL resection and medial meniscectomy. This may have been the result of incomplete meniscectomy.

In a second study, the generation of mild osteoarthritic lesions as a result of ACL resection in the goat was investigated further. This procedure is relatively non-aggressive and potentially reversible and as such, presents an additional option for the evaluation of MSC therapy in osteoarthritis. The second study was conducted to validate that the mild osteoarthritic symptoms seen at three months progressed to a more severe form with greater damage to the articular surface at a later time. In this study, goats, which underwent unilateral ACL resection in combination with a mild exercise regime, developed symptoms of osteoarthritis in three months. The symptoms mainly were osteophytic changes with little damage to the cartilage surface.

By 6 months, there was more severe chondral damage. This confirmed that the ACL resection in the goat stifle would lead to cartilage changes similar to early osteoarthritis in humans.

Most approaches to treatment of osteoarthritis available today involve control of symptoms with little impact on erosion of the cartilage. Cell therapy offers potential opportunities for intervention by reversing or inhibiting cartilage erosion. A number of approaches are possible that involve either direct implantation of chondrocytes or the delivery of appropriate mitogens or growth factors that may stimulate host chondrocyte proliferation. Other approaches involve the delivery of cell binding or cytotoxic factors to enhance the local progenitor cell population, leading ultimately to the reversal of the degradative process. Much of the work in this area has centered around so-called engineered cartilage constructs, i.e., the cultivation of chondrocytes on a biomatrix scaffold in an *ex vivo* setting, with subsequent delivery of the construct to the lesion site. Other approaches have relied upon the development of procedures involving the fixation of implanted cells beneath a sutured flap of ectopic tissue, either fascia or periosteum. None of these methods, however, is likely to be applicable in mechanically stabilizing the damaged or diseased joint.

In accordance with an aspect of the present invention, there is provided a method of repairing a joint in an animal. The method comprises administering to the joint mesenchymal stem cells. The animal may be a mammal, and in particular, may be a human or non-human primate.

The mesenchymal stem cells may be autologous to the recipient, or may be allogeneic to the recipient.

The mesenchymal stem cells may be obtained by means known to those skilled in the art. For example, the mesenchymal stem cells may be obtained from a bone marrow aspirate, and then expanded in culture. Once expanded in culture, the mesenchymal stem cells are administered to the joint.

The mesenchymal stem cells may be administered to the joint in conjunction with an acceptable pharmaceutical carrier. The selection of a suitable carrier is within the skill of the ordinary artisan. Suitable pharmaceutical carriers include, but are not limited to, hyaluronan, chemically modified hyaluronan, saline, phosphate buffered saline, chondroitin sulfate, glucosamine, mannosamine, proteoglycan, proteoglycan fragments, chitin, chitosan, or other polysaccharide or polymer material.

Applicants have discovered that mesenchymal stem cells, when administered to a joint, provide for the repair and stabilization of a damaged joint, where such damage is due to injury, inflammation, and/or a disease or disorder such as osteoarthritis, for example. The mesenchymal stem cells need not be administered in a scaffold, although a scaffold can be employed. When administered to a joint, the mesenchymal stem cells differentiate into cartilaginous tissue, including meniscal tissue. Although the scope of the present invention is not intended to be limited to any theoretical reasoning, it is believed that the mesenchymal stem cells, when administered to the joint, respond to the destructive forces on the joint, due to the missing and/or damaged tissue, whereby the mesenchymal stem cells differentiate into fibrocartilage tissue. Thus, the mesenchymal stem cells, when administered to a joint, are capable of replacing missing and/or damaged tissue in the joint, including meniscal tissue. Thus, the administration of mesenchymal stem cells to a joint provides for regeneration of cartilaginous tissue, including meniscal tissue, in the joint, thereby providing for repair and stabilization of the joint, as well as reducing pain in the joint and reducing subchondral bone sclerosis.

Thus, the mesenchymal stem cells may be administered to a joint to provide for the repair and stabilization of damaged, injured, or inflamed joints. The damage, injury, or inflammation may be associated with a disease or disorder, such as osteoarthritis, rheumatoid arthritis, gout, reactive arthritis, psoriatic arthritis, or juvenile arthritis, for example. It also may result from an osteoarthrosis or chronic disease of the joint of noninflammatory character.

Joints which may be repaired and/or stabilized, and/or in which inflammation may be reduced, include, but are not limited to, knee joints, hip joints, shoulder joints, elbow joints, ankle joints, tarsal and metatarsal joints, wrist joints, spine, carpal and metacarpal joints, and the temporal mandibular joint.

The mesenchymal stem cells are administered in an amount effective to repair and/or stabilize a joint in the recipient. In general, the mesenchymal stem cells are administered in an amount ranging from about 1×10^4 to about 1.5×10^8 , preferably from about 1×10^5 to about 1×10^8 , more preferably from about 1×10^6 to about 1×10^7 . The exact number of cells is dependent upon a variety of factors, including, but not limited to, the age, weight, and sex of the patient, the extent and severity of the damage or injury to the joint, or of the disease affecting the joint, the degree of exudation within the joint, the joint space, and other anatomical characteristics that will influence the delivery. Injury to a specific joint may be determined by common medical practice, including but not limited to X-ray and MRI data, visualization by arthroscopy, and the review of a medical history and physical examination of the patient.

The invention now will be described with respect to the drawings, wherein:

Figure 1. Effect of MSCs on the formation of meniscal-like tissue in goat knees previously destabilized by a combination of ACL resection and medial meniscectomy. Immature meniscal-like tissue (black arrow) was formed in the area between the medial condyle (MC) and medial tibial plateau (MTP) in knees, previously destabilized by ACL resection and medial meniscectomy and exposed to MSCs, of G151 (A), G154 (B) and G163 (C).

Figure 2. Effect of MSCs on the development of cartilage lesions on the middle medial condyle in goat knees previously destabilized by a

combination of ACL resection and medial meniscectomy. Cartilage lesions graded as described in Table 2 and with scores indicated in Table 3 developed on the middle medial condyle of vehicle-only goats (G102, G127, and G143, top panel left, middle and right images, respectively). MSCs injected along with the vehicle prevented the development of severe lesions at this site in several animals, for example, in the case of G151 (bottom panel, middle image) but not in all cases, as in the case of G166 (bottom panel, right image).

Figure 3. Gross appearance of tissue 6 months post-surgery.

Gross appearance of the tibial surfaces with menisci attached (A and C) and the anterior and middle medial condyle (B and D) of an osteoarthritic goat knee injected with HA (A and B) and with GFP-transduced MSCs plus HA (C and D). Arrows indicate the meniscal neotissue formed in a joint exposed to MSCs and to a synovial-like proliferation noted in a control goat knee. Asterisk indicates osteophyte formation.

Figure 4. Histological Analysis of Meniscal Neotissue.

Fluorescence micrographs of meniscal tissue show GFP-positive cells at the condylar surface of the meniscal neotissue (B and C). A negative micrograph was taken of the posterior of the cut tissue not exposed to the joint environment. Cells in the center of the tissue bound the anti-Type II collagen antibody (D through F). Original magnification was 200x for A through E and 100x for F.

Figure 5. Histological analysis of the middle medial condyle of 3 – month goats that received an intraarticular injection of sodium hyaluronan (HA-treated group) or intraarticular injection of MSCs suspended in sodium hyaluronan (HA + MSC – treated group). Transverse sections of the middle medial condyle from HA-treated goats (n=3, left panels) and from HA+ MSC treated goats (n=6, center and right panels). The arrows point to osteophytes.

Figure 6. Macroscopic appearance of tibial plateau of animals treated with allogeneic cells suspended in a solution of sodium hyaluronan either 1 or 6 weeks following complete medial meniscectomy. Control animals were treated by injection with sodium hyaluronan only. In the treated groups the neomeniscal tissue was detached from the tibial plateau and appeared to provide a bearing surface.

The invention now will be described with respect to the following examples; however, the scope of the present invention is not intended to be limited thereby.

EXAMPLE 1

A total of 12 castrated male Western Cross goats were obtained that were confirmed to be negative for Q fever, brucellosis, and Caprine Arthritis Encephalitis. The goats were randomized into 4 groups that were not different from each other by age or weight. All goats underwent a bone marrow aspiration to obtain mesenchymal stem cells (MSCs) and surgery to create instability in one knee for the development of experimental osteoarthritis. Goats were subjected either to resection of the ACL (n=6) or to total medial meniscectomy (n=6). After a 2 week recovery period, the goats were exercised 5 days each week for 12 weeks. Autologous green fluorescent protein (GFP)-transduced mesenchymal stem cells then were introduced into both operated and contralateral control joints. All goats in each group received injections of 5 ml of a 1×10^6 cell/ml suspension with (n=3) or without (n=3) high molecular weight hyaluronan (4 mg/ml). The joints were examined upon necropsy after 7 days. In every case, GFP-transduced cells were detected in the synovial fluid and synovial fluid lavage, and were collected from the synovial fluid in a viable state and could be expanded in culture. Fluorescent microscopy revealed that the added cells had colonized and integrated with surface layers of soft tissue within the joint, including meniscus. These observations demonstrated that mesenchymal stem cells can be delivered successfully to an osteoarthritic joint by direct

injection, that the cells are retained within the joint, colonize soft tissue surfaces, and can be recovered in a viable form after 1 week.

EXAMPLE 2

A total of 24 castrated male Western Cross goats were obtained that were confirmed to be negative for Q fever, brucellosis, and Caprine Arthritis Encephalitis. The goats were randomized into 4 groups that were not different from each other by age. All goats underwent a bone marrow aspiration to obtain mesenchymal stem cells (MSCs) and surgery to create instability in one knee for the development of experimental osteoarthritis. The groups were shown in Table 1.

Table 1			
Group	n	Cell injection	Sacrifice
1	3	Vehicle only (5ml) 6 weeks post-op.	12 weeks post- op.
2	6	GFP transduced MSCs & vehicle 6 weeks post-op.	12 weeks post- op.
3	6	Vehicle only (5ml) 6 weeks post-op.	26 weeks post- op.
4	9	GFP- transduced MSCs & vehicle 6 weeks post-op.	26 weeks post- op.

Groups 1 and 2 were not significantly different with respect to weight (Student's t-test, $p=0.68$) (Table 2); however, Group 4 was heavier than the corresponding control group (Group 3) (t-test, $p=0.001$). Goats were group-housed and fed a commercial ruminant diet of grain feed and hay.

The weight of all goats, at surgery to destabilize one stifle, at injection of mesenchymal stem cells, and at sacrifice is given in Table 2 below.

Table 2

Ear tag No.	Osiris Animal No.	Group	Weight at Surgery (kg)	Weight at Injection (kg)	Weight at Sacrifice (kg)
350	G102	Vehicle alone/12 wk sacrifice	93.2	81.8	92.7
394	G127	Vehicle alone/12 wk sacrifice	82.3	67.7	76.4
390	G143	Vehicle alone/12 wk sacrifice	70.0	59.6	66.4
Mean			81.8	69.7	78.5
SD			11.6	11.2	13.3
367	G151	Vehicle + cells/12 wk sacrifice	86.8	76.8	84.1
379	G154	Vehicle + cells/12 wk sacrifice	79.6	70.0	70.5
329	G163	Vehicle + cells/12 wk sacrifice	70.9	68.2	68.6
336	G164	Vehicle + cells/12 wk sacrifice	75.0	65.5	64.1
342	G165	Vehicle + cells/12 wk sacrifice	89.1	81.4	84.1
352	G166	Vehicle + cells/12 wk sacrifice	73.6	66.8	73.2
Mean			79.2	71.5	74.1
SD			7.4	6.3	8.3
324	G144	Vehicle alone/26 wk sacrifice	80.0	67.3	90.9
355	G152	Vehicle alone/26 wk sacrifice	84.1	64.6	80.0
319	G153	Vehicle alone/26 wk sacrifice	85.5	65.0	81.4
302	G137	Vehicle alone/26 wk sacrifice	80.5	67.7	80.5
338	G139	Vehicle alone/26 wk sacrifice	85.0	72.7	94.1
387	G094	Vehicle alone/26 wk sacrifice	78.2	69.6	84.1
Mean			82.2	67.8	85.2
SD			3.0	3.0	5.9
326	G112	Vehicle + cells/26 wk sacrifice	97.7	79.1	97.3
395	G114	Vehicle + cells/26 wk sacrifice	111.8	88.6	118.6
363	G120	Vehicle + cells/26 wk sacrifice	90.9	76.4	83.2
392	G122	Vehicle + cells/26 wk sacrifice	100.0	80.5	93.6
327	G131	Vehicle + cells/26 wk sacrifice	90.9	76.4	87.7
332	G141	Vehicle + cells/26 wk sacrifice	110.9	89.1	106.4
389	G150	Vehicle + cells/26 wk sacrifice	79.1	64.1	80.9
378	G167	Vehicle + cells/26 wk sacrifice	72.7	66.4	83.6
391	G168	Vehicle + cells/26 wk sacrifice	81.8	68.6	90.9
Mean			92.9	76.6	93.6
SD			13.6	9.0	12.3

At least two weeks prior to surgery, marrow was aspirated from the iliac crest of each goat and mesenchymal stem cells were isolated and cultured from the aspirates using the following procedure. Marrow was added to Complete Human MSC (hMSC) Medium (low-glucose DMEM containing 10% fetal bovine serum from selected lots, and Penicillin-Streptomycin at 10 mL per liter) and centrifuged to pellet the cells and remove the fat layer. The cells were washed with medium and plated on culture dishes at 100,000-400,000 cells/cm². All preparations were cultured

at 37°C in a humidified atmosphere containing 5% CO₂. Non-adherent cells were removed 3-5 days after plating at the time of the first medium change, and the medium was changed twice weekly thereafter. When culture dishes became almost confluent, cells were detached with 0.05% (w/v) trypsin containing 1 mM EDTA for 5 min at 37°C. For subculturing, MSCs were plated in T-185 flasks at 0.5-1.0x10⁶ cells per flask in 35 mL Complete hMSC Medium. MSCs not immediately used were cryopreserved by freezing in MSC Freezing Medium (40 ml of Complete MSC Medium, 5 ml of FBS, and 5 ml of DMSO).

Human MSCs may be isolated and cultured according to the method disclosed in US 5,486,359. Human MSCs also may be purchased from BioWhittaker (Walkersville, MD). The use of allogeneic MSCs is discussed in PCT Application No. PCT/US99/05351.

Instability of one stifle in each goat was created by surgical resection of the ACL and medial meniscectomy. On the day prior to surgery, feed was removed and just prior to surgery the goats were anesthetized with torbutrol (pre-analgesic) and a ketamine and diazepam cocktail (for induction). One hind limb was clipped from tarsus to the level of the coxofemoral joint and cleaned in an aseptic manner. The animal was transported to the operating room and anesthetized using isofluorane where a final sterile preparation was performed using a hanging leg technique. The leg was draped using towels and the distal foot wrapped in sterile towels and vetwrap. A lateral arthrotomy was performed and the anterior (cranial) cruciate ligament was excised from its attachment on the medial aspect of the lateral femoral condyle using a #11 blade. This proximal attachment was brought forward (anterior) and the entire cruciate ligament was excised from its tibial attachment. The caudal horn of the meniscus was grasped with hemostat and its axial (lateral) attachment was excised from its tibial attachment. Working from caudal to lateral, then cranial, the meniscus was excised from attachments until it was completely removed. The stifle was moved in a drawer test to assure that the entire cruciate ligament had been excised. The

joint capsule was closed using absorbable synthetic suture material (examples include Vicryl, PSD, Dexon, Maxon, etc.) in a simple continuous or cruciate pattern. The lateral fascia was closed using 0 or 2-0 absorbable synthetic suture material in a continuous pattern. The subcutaneous tissues were closed using 2-0 absorbable synthetic suture material in a subcuticular pattern. The skin was closed using skin staples.

Analgesics were given twice a day for three days, post-operatively. The incision was monitored for signs of infection, including redness, exudate, and excessive swelling. The skin staples/sutures were removed in two weeks. After a recovery period of two weeks, all animals were exercised for five days a week until sacrifice. The exercise regimen consisted of a run approximately 90 m in length.

Preparation of Transduced MSCs for Injection into the Knee Joint

The plasmid pOT24, which includes a polynucleotide sequence encoding GFP protein, was transfected into the GP+E86 packaging cell line, and virus was produced by the modified GP+E86 cells. This virus then was transduced into the PG13 packaging cell line, and virus was produced by the modified PG13 cells.

MSCs, cryopreserved at the end of primary culture, were thawed and transduced with retrovirus produced from the PG13 (mouse 3T3-based) packaging cell line containing a gibbon-ape envelope (Coffin *et al*, Retroviruses, Cold Spring Harbor Laboratory Press, Cold Spring Harbor, N.Y., pgs. 71-119, 1997). The virus carried the sequence for the enhanced green fluorescent protein of the jellyfish Aequorea victoria. The standard transduction was performed as follows: goat mesenchymal stem cells were cultured at 37°C in 5% CO₂ in air overnight in T80 flasks after which the culture medium in each flask was replaced with 15 mL of transduction cocktail for centrifugal transduction, after which 2 mL of fresh medium was added and the incubation continued. Centrifugal transduction was performed as follows: culture medium in each flask was replaced with 15 mL of

transduction cocktail and centrifuged in a Beckman GS-6R centrifuge using flask carriers at different centrifugal forces and duration at 32°C. Following centrifugation, 15 mL of fresh medium was added to each flask. A second transduction protocol was performed the following day. Cells were selected in G418 at a concentration of 1.0 mg/mL and maintained in culture. After G418 selection the transduced MSCs were expanded to the end of passage 2 (P2) culture, and trypsinized and frozen until required for injection. Transduction efficiency was determined using flow cytometry prior to cryopreservation.

Vials containing the cryopreserved transduced goat MSCs were thawed rapidly at 37°C and added to 40 ml of hMSC Complete Medium. The cells were centrifuged for 5 min at 1500 rpm and 20°C and resuspended in 5 ml PBS. 50 µl cell suspension was removed for determination of viable cell count using Trypan Blue. A total of 10×10^6 cells were washed with 20 ml PBS twice and resuspended in 5 ml of 4 mg/ml Hyalartin V (Pharmacia) using a 12-ml syringe with an 18G needle attached. The cell suspension was aspirated into the syringe for injection into the goat knee and 1-ml PBS added to the tube for washing.

Injection of Transduced Goat MSCs into the Goat Stifle

The goats were weighed and blood was collected to obtain serum. The knee area was shaved and the goats were anesthetized and intubated. After acquiring cranial to caudal and lateral radiographs of both knees, the goat was placed in dorsal recumbency with the knee to be injected held up. The area around the knee was sterilized and the knee was flexed and extended 20 times to circulate synovial fluid. With the knee placed in 70-90° flexion, as much fluid as possible was aspirated from the joint and retained for analysis. With the knee in the same position, 10-20 ml PBS was injected into the joint laterally. An 18G needle was inserted just proximal to the meniscus and posterior to the lateral edge of the patellar ligament, through the triangle formed by the epicondyle of the femur, the meniscal/tibial plateau and the notch formed by their junction. After flexing and extending 20 times

the lavage was aspirated from the joint and retained. A three-way stopcock with an 18G needle attached was inserted into the triangle described above on the medial side of the joint, just medial to the patellar ligament. With the stopcock in the open position, the syringe containing the cell suspension prepared as described above was attached to the stopcock and the cell suspension injected into the joint capsule. Any suspension remaining in the stopcock was washed with 1ml PBS. The joint was flexed and extended 20 times and the goat was maintained in this position for at least 10 min before recovery and transfer to the holding pen.

Goat Necropsy and Tissue Collection

Group 1 and 2 goats were sacrificed six weeks after injection of transduced cells into the joint. The popliteal and inguinal lymph nodes were collected from both operated and contralateral control limbs before disarticulation at the hip. Radiographs were taken and synovial fluid was collected without lavage and also after a 10 ml PBS lavage. After aspirating the lavage the joint was dissected and the following tissues collected: joint/synovial capsule lining, fat pad, extensor digitorum longus tendon, posterior cruciate ligament and lateral meniscus. Any repair medial meniscal tissue was also collected.

After dissection, 13 areas of cartilage on both the operated and contralateral control joints and both joints of control animals were graded visually using the grading system described in Table 3 below.

Table 3

Score	Description
< 0.5	Within normal limits.
0.5	Minor roughness.
1.0	Chondromalacia evident but not severe.
1.5	Erosion of cartilage with fibrillation. Severe chondromalacia.

2.0	Defined lesion. No exposure of subchondral bone.
2.5	Exposure of subchondral bone. Advanced lesion.
3.0	Complete degradation of cartilage.

The selected areas were located on the protected and unprotected sections of the medial and lateral tibial plateaus, the anterior, middle and posterior sections of the medial condyle, the middle and posterior sections of the lateral condyle, the lateral, central and medial sections of the trochlear ridge and on the patella. Using a scalpel, cartilage samples from the middle and lateral medial condyles, and from the unprotected area of the medial and lateral tibial plateaus were obtained. Portions of all tissues collected were snap frozen for molecular analysis and fixed in formalin for histological analysis. The joints also were fixed in formalin. All joints were photographed prior to fixation and photographed and re-examined after fixation to confirm grading scores and to note the presence of osteophytes. The distance between the medial and lateral trochlear ridges was measured and expressed as the Trochlear Distance (TRD). Segments of the middle and lateral medial condyles, and the unprotected area of the medial and lateral tibial plateaus were cut using a saw and both decalcified and embedded in paraffin for histological analysis or embedded in methylmethacrylate without decalcification. Some contralateral joints were treated in the same manner as the operated joint and evaluated as control tissues.

Radiography

Radiography was performed prior to initial surgery, at injection, and at sacrifice.

Results and Discussion

At 3-month sacrifice, all operated joints (Groups 1 and 2, Vehicle only, and + Cells) were fibrotic and effused. Synovial fluid volumes as an indication of the extent of the effusion, cartilage score, and the TRD as an

indication of subchondral changes or osteophyte broadening of the trochlear groove are given in Table 4 below.

Table 4

Goat ID	Group	Effusion (Syn. Fluid Volume ml)	TRD (% increas e over control joint)	Cartilage Score on Middle Medial Condyle (Scale 0-3)	Meniscal-Like Structures
G102	Vehicle	8.6	19.7	2.0	No visible repair of the medial meniscus (MM).
G127	Vehicle	3.5	14.1	2.0	Anterior fibrous MM repair tissue sampled and fixed.
G143	Vehicle	6.0	24.4	2.0	Anterior fibrous MM repair tissue sampled and fixed.
G151	+ Cells	4.0	11.5	2.0 (Small Lesion)	Vascularized meniscus-like mass found over the unprotected area of the medial tibial plateau. Opaque, glistening.
G154	+ Cells	1.4	9.3	1.0	Anterior and posterior repair of medial meniscus. Posterior piece-opaque, glistening.
G163	+ Cells	6.5	2.8	1.5	Anterior and posterior repair of medial meniscus. Posterior piece-opaque, glistening.
G164	+ Cells	7.0	3.2	2.0	Anterior and posterior repair of medial meniscus. Posterior piece-opaque, glistening but small and not organized.
G165	+ Cells	10.5	20.5	1.0	Meniscal-like material on the protected medial tibial plateau, anterior and posterior. Laying on top of bony,

					calcified mass on the posterior medial tibial plateau.
G166	+ Cells	10.0	18.6	2.5 (3.0)	Anterior and posterior repair of medial meniscus. Posterior piece-opaque, glistening but small and not organized.

All operated joints showed osteophyte formation.

In four of the six knees that were treated with MSCs the amount of osteophyte formation was lower. Osteophyte formation at other sites on the joint in these goats also was lower when compared to knees exposed to hyaluronan alone. In all cases there was severe osteophyte formation on the posterior medial tibial plateau; however, the newly formed surface in the knees exposed to MSCs seemed to be smoother and hematoma was noted at this site in the case of two of the three vehicle-only goats. In the case of G165 (MSCs and vehicle) the osteophyte manifested itself as a mass of hard, calcified tissue (31.2mm x 41.29mm x 23.65mm) topped by a meniscal-like structure. All contralateral joints were normal in appearance and showed no effusion at sacrifice.

In all six '+MSC' goats there was tissue with the appearance of "immature meniscus" covering some of the exposed part of the medial tibial plateau, and in 3 cases this tissue was organized. Figures 1A, 1B, and 1C show the appearance and location of the repair tissue for G151, G154 and G163, respectively. In these cases the newly regenerated tissue occupied a slightly posterior location in the joint because of the altered mechanical environment. In the two cases where the tissue was most organized and not as posterior on the joint (G154 and G163), there appeared to be some protection of the cartilage on the middle medial condyle and less osteophyte formation on the femoral condyle and groove indicating less severe osteoarthritis. In the case of G151 there also seemed to be some protection with a much smaller lesion formed. In these cases, the degree of effusion

and the change in TRD were minimal (Table 4). Thus, the immature meniscal-like tissue was regenerated in an area that cushioned the opposing surfaces of the medial condyle and medial tibial plateau and protected the joint from developing osteoarthritis as a result of the altered mechanical loading in these joints.

In one case (G166) the repair tissue did not protect the articular surfaces, as it formed too posterior on the medial tibial plateau. Figure 2 shows the degree of protection afforded by the meniscal-like tissue in G151 and G154 (bottom panel). Cartilage damage was significantly less in these joints, which had been injected with MSCs, compared to that found in vehicle-only joints (Figure 2, top panel). Osteophyte formation on the medial aspect of the medial condyle also was significantly less in these MSC injected joints compared to 'Vehicle Only' goats (Fig. 2). Limited fibrous, poorly organized, meniscal repair was observed in 2 of 3 'Vehicle Only' goats on the anterior aspect of the joint. In neither case was the mass or degree of organization as significant as that observed in the '+Cells' group, and there was no apparent protection of the joint as indicated by the Cartilage Score (Table 4).

The above results show that autologous mesenchymal stem cells infused into arthritic stifles of goats, six weeks after combined medial meniscectomy and ACL resection, stimulated the production of meniscus-like tissue in the joints of 4 out of 6 goats sacrificed six weeks post infusion. No similar tissue was observed in the joints of 3 goats infused with carrier only.

In the joints in which the meniscus-like tissue was observed, the course of the progressive destruction of hyaline cartilage on the articular surface was slowed, based on gross scoring of the joint surface; i.e., the injection of mesenchymal stem cells prevented the rapid destruction of the joint cartilage. This effect was not observed in the carrier-only control joints. Other changes, joint effusion, and broadening, also were decreased in the MSC-infused group, which is consistent with the protective effect of the mesenchymal stem cells treatment. These observations show that

mesenchymal stem cells, when injected into arthritic joints in the goat stifle, are retained in the joint for a sufficient period to have a therapeutic effect. In the results summarized here, injected mesenchymal stem cells stabilized the joint and protected the articular surfaces against the progressive degeneration observed in control joints.

In 4 out of 6 goats at 3 months and in 7 out of 9 goats at 6 months, the generated meniscal-like tissue was somewhat organized with a hyaline-like appearance. (Figure 3C.) No similar tissue was observed in the joints of the 3-month control goats infused with HA alone; however, thin synovial proliferation was noted in the 6-month control joints (Figure 3A). This tissue was found posterior to the weight-bearing area of the destabilized osteoarthritic joint.

In those joints where organized meniscal-like tissue was observed, the progressive destruction of cartilage on the articular surface was slowed, based on gross scoring of the joint surfaces. Figure 3B shows the appearance of the medial condyle of a 6-month control goat with complete degradation of articular cartilage across the entire surface and repopulation of the area with osteophyte. Protection of this surface was noted in test joints exposed to MSCs (Figure 3D). This effect was not observed in the vehicle only, control joints. Other changes such as joint effusion, osteophyte formation on the femoral condyle and joint broadening also were reduced, consistent with the protective effect of the MSC treatment.

Examination of the organized meniscal neotissue at 3 months by fluorescence microscopy indicated the presence of GFP-positive cells at the surface of the tissue (Figures 4B and 4C). Immunohistochemical staining of the posterior meniscal-like tissue induced a dense, cellular Type I collagen-positive, fibrous network (not shown) with small areas of more rounded cells that were Type II collagen-positive (Figures 4D through 4F).

For the 6-month animals, the extent of damage, based on cartilage surface scores, is greater in the control goats than those that received the mesenchymal stem cells, as shown in Table 5.

Table 5

Eartag #	Goat #	Weight (Kg)	Group	Middle Medial Condyle			Synovial Proliferatio n	Whitish Hyaline-like
				Lesion Size (mm)	Cartilage Score	Note		
324	G144	90.91	Vehicle	20.9x8.9	3.5	Osteophyte in lesion	(pinkish)	Yes, attached to MTP
355	G152	80.00	Vehicle	18.9x10.7	3.5	Osteophyte in lesion	Yes	
319	G153	81.36	Vehicle	27.9x14.6	3.5	Osteophyte in lesion	Yes	
302	G137	80.45	Vehicle	15.6x2.6	3.5	Osteophyte in lesion	Yes	
338	G139	94.09	Vehicle	22.5x11.5	1.5			Small
387	G094	84.09	Vehicle	17.7x11	3.5	Osteophyte in lesion	Yes	
Mean/S D					3.17	0.82		
326	G112	97.27	Cells	22.7x11.3	3.5	Osteophyte in lesion		Yes
395	G114	118.64	Cells	17.5x12.3	2.5		Yes	
363	G120	83.18	Cells	12.3x7.7	1			Yes

392	G122	93.64	Cells	25.4x11.3	2.5			V. Small
327	G131	87.73	Cells	14.5x10.4	2			Yes
332	G141	106.36	Cells	24.9x12	2			Small
389	G150	80.91	Cells	11.5x4.5	1.5			Yes
378	G167	83.64	Cells	10x6	1			Yes
391	G168	90.91	Cells	15.4x8.9	2			Yes
Mean/S D					2.00	0.79		

One application of the discovery is the reduction of pain by way of meniscal tissue regeneration between opposing bone or osteochondral surfaces.

Another application of the above results is to forestall or eliminate the need for joint replacement. Still another application is the reduction of inflammation in a damaged or diseased joint, thus leading to the reduction of pain and to the restoration of function of the joint.

EXAMPLE 3

This example describes the histological analysis of the medial middle condyle of 3-month goats that received intraarticular injection of sodium hyaluronan or intraarticular injection of MSCs suspended in sodium hyaluronan (HA+MSC treated group). Transverse sections of the middle medial condyle from HA-treated goats (n=3, left panels) and from HA+MSC treated goats (n=6, center and right panels) are shown in Figure 5.

The distal femur taken from the knee joint of treated and control animals was examined histologically. Transverse sections of the middle medial condyle from all operated joints from goats sacrificed at 3 months are shown. Sections from the contralateral joints of these animals were all histologically normal.

In the three HA-treated joints several structural changes were evident. These included (1) thickening of the subchondral bone plate, (2) reorganization of trabecular bone, (3) formation of medial osteophytes, and (4) fibrillation of the cartilage layer.

Osteophytes were particularly prominent in the control group (Figure 5, left panel) and these are marked with an arrow. In the treated group, there was significantly less osteophyte formation associated with those joints where there was evidence of meniscal regeneration (Figure 5, middle panel) and the condyles had a more symmetrical appearance, suggesting that they may have been less exposed to abnormal mechanical forces. The medial

condyles from 2 of the 6 treated animals showed evidence of significant osteophyte formation (Figure 5, right panel, marked with arrow). In these joints there was less evidence of formation of neomeniscal tissue.

Lesions in the articular layer were pronounced in the HA-treated group and can be seen as deep fissures (Figure 5, left panel, top) or as erosion with loss of matrix staining (Figure 5, left panel, bottom). In 4 of the 6 treated animals the cartilage layer was less damaged (Figure 5, middle panel), although there was loss of surface staining (Figure 5, middle panel, second from top) and some superficial fibrillation (Figure 5, middle panel, third from top). Again, in 2 of the 6 treated animals there was significant damage to the cartilage including fissuring (Figure 5, right panel, top) and erosion (Figure 5, right panel, bottom), suggesting that there was little regeneration in these joints.

In the bone area immediately beneath the cartilage surface (the subchondral plate) there were some changes evident. In the untreated group (Figure 5, left panel) there was evidence of plate thickening, as seen by more intense staining. This can be seen by comparing the left panel, top image with the center panel, top image, for instance, where the differences in plate thickening are evident. In addition there were changes within the trabecular bone suggesting that the trabeculae were thicker and closer together in the untreated group (Figure 5, left panel) compared to the treated group (Figure 5, center and right panels). In 2 out of 6 animals in the treated group there were substantial bony changes (Figure 5, right panel). As mentioned previously these animals had less neomeniscal tissue formation compared to the others.

EXAMPLE 4

Introduction

The purpose of this experiment was to demonstrate the effect of administration of MSCs derived from an unmatched donor in a model of knee injury in the goat. In this case, injury to the stifle joint was created by complete medial meniscectomy without ACL resection, a procedure that has

been shown to cause degenerative changes in the joint similar to osteoarthritis. No immunosuppressive therapy was given.

Methods

Study Design The animals used in the study were castrated male Western cross goats (n=20) and were confirmed to be free of Q fever, brucellosis, and Caprine Arthritis Encephalitis. These were randomized into 4 groups that did not differ by age. Total unilateral medial meniscectomy was carried out and, after a 2-week recovery period, the animals were subjected to an imposed exercise regimen. The operated joint was treated by injection of a suspension of 10^7 allogeneic MSCs in 5 ml of sodium hyaluronan (4mg/ml) either 1 or 6 weeks after the surgical procedure. The three preparations of allogeneic donor cells were randomly distributed among the recipient animals. Control animals received 5 ml sodium hyaluronan without cells. The study design is summarized in Table 6.

Table 6. Study design for the evaluation of allogeneic MSCs in the treatment of knee injury resulting from complete medial meniscectomy (MMX)

Group	n	Surgical Procedure (unilat.)	Injection	Time of Injection (Wks)	Time to Sacrifice (Mo)
1	5	MMX	HA	1	3
2	5	MMX	HA	6	3
3	5	MMX	HA + MSC	1	3
4	5	MMX	HA + MSC	6	3

The exercise regimen began two weeks after injection and was maintained until sacrifice at 12 weeks following the surgical procedure.

Cranial to caudal and lateral radiographs of both stifles were taken prior to the initial surgery, and at sacrifice.

Preparation of Cells Vials containing the cryopreserved transduced allogeneic goat MSCs were thawed at 37°C and washed with hMSC media. The cells were centrifuged for 5 min at 1500 rpm and 20°C and resuspended in 10 ml PBS. 50 µl cell suspension was removed for determination of viable cell count using Trypan Blue. After a second PBS wash (20 ml), 10×10^6 cells were pelleted in a 50 ml sterile tube and resuspended in 5 ml Hyalartin V (4 mg/ml) using a 12-ml syringe with an 18 ga. needle.

Injection Prior to injection of cells into the operated knee joint, goats were weighed and a blood sample was collected to obtain serum. The area around the knee was sterilized and placed in 70-90 degrees of flexion and flexed and extended 20 times to circulate synovial fluid throughout the articular space. As much fluid as possible was aspirated from the proximal trochlear groove. An 18-ga. needle was inserted posterior to the medial edge of the patellar ligament, through the triangle formed by the epicondyle of the femur, the meniscal/tibial plateau and the notch formed by their junction. A syringe containing the cell suspension was attached to the needle and the cell suspension injected into the joint capsule. The joint was flexed and extended 20 times and the goat was maintained in the prone position for approximately 10 minutes as anesthesia was removed. The animals were taken to a holding pen when there was evidence of recovery and normal breathing. The goats were then returned to free range.

Exercise The exercise regimen consisted of 12 runs on a circular track of outside circumference of 28.6 m and inside circumference of 16.3 m. This was carried out once a day, five days per week.

Tissue Collection The operated and contralateral joints were harvested by disarticulation at the hip, photographed and evaluated for macroscopic changes. The joints were then fixed in formalin and were photographed and re-examined after fixation to confirm grading scores and to note the presence of osteophytes.

Results

Gross evaluation of joints on sacrifice showed the presence of repair tissue associated with the posterior medial compartment in joints treated with allogeneic MSCs (Figure 6). This repair tissue appeared to be hyaline in nature and detached from the tibial plateau so that a bearing surface was established. Control (sodium hyaluronan only-treated) animals had evidence of synovial proliferation of this site, which was generally attached to the proximal tibia with minimal extension into the articulating surfaces.

Conclusion

These observations suggest that treatment of the meniscectomized knee by direct injection of a suspension of allogenic MSCs results in the rapid organization of a neomeniscal tissue and the potential for chondroprotection. Direct injection of allogeneic MSCs to the joint space may therefore be applied in the treatment of joints damaged, for example, as a result of meniscal injury.

The disclosures of all patents, publications (including published patent applications), and database accession numbers are incorporated herein by reference to the same extent as if each patent, publication, and database

accession number were specifically and individually incorporated by reference.

It is to be understood, however, that the scope of the present invention is not to be limited to the specific embodiments described above. The invention may be practiced other than as particularly described and still be within the scope of the accompanying claims.

WHAT IS CLAIMED IS:

1. A method of repairing a joint in an animal, comprising:
administering to said joint mesenchymal stem cells.
2. The method of Claim 1 wherein said mesenchymal stem cells are administered to said joint in conjunction with an acceptable pharmaceutical carrier.
3. The method of Claim 2 wherein said pharmaceutical carrier is hyaluronan.
4. The method of Claim 1 wherein said joint is selected from the group consisting of knee, hip, shoulder, ankle, wrist, elbow, tarsal and metatarsal joints, spine and carpal and metacarpal joints.
5. The method of Claim 1 wherein said mesenchymal stem cells are autologous to the recipient.
6. The method of Claim 1 wherein said mesenchymal stem cells are allogeneic to the recipient.
7. A method of treating osteoarthritis in an animal, comprising:
injecting into a joint mesenchymal stem cells in conjunction with an acceptable pharmaceutical carrier.
8. The method of Claim 7 wherein said carrier is hyaluronan.
9. The method of Claim 7 wherein said joint is selected from the group consisting of knee, hip, shoulder, ankle, wrist, elbow, tarsal and metatarsal joints, spine, carpal and metacarpal joints, and the temporal mandibular joint.
10. The method of Claim 7 wherein said mesenchymal stem cells are autologous to the recipient.
11. The method of Claim 7 wherein said mesenchymal stem cells are allogeneic to the recipient.
12. A method of reducing inflammation in a joint in an animal, comprising:
administering to said joint mesenchymal stem cells.
13. The method of Claim 12 wherein said mesenchymal stem cells are administered in conjunction with an acceptable pharmaceutical carrier.
14. The method of Claim 13 wherein said acceptable pharmaceutical carrier is hyaluronan.

15. The method of Claim 12 wherein said joint is selected from the group consisting of knee, hip, shoulder, ankle, wrist, elbow, tarsal and metatarsal joints, spine, carpal and metacarpal joints, and the temporal mandibular joint.

16. The method of Claim 12 wherein said mesenchymal stem cells are autologous to the recipient.

17. The method of Claim 12 wherein said mesenchymal stem cells are allogeneic to the recipient.

18. A method of regenerating meniscal tissue in a joint in an animal, comprising:

administering to said joint mesenchymal stem cells

19. The method of Claim 18 wherein said mesenchymal stem cells are administered to said joint in conjunction with an acceptable pharmaceutical carrier.

20. The method of Claim 19 wherein said administration is by injection to the joint space of said joint.

21. The method of Claim 19 wherein said pharmaceutical carrier is hyaluronan.

22. The method of Claim 18 wherein said joint is selected from the group consisting of knee, hip, shoulder, ankle, wrist, elbow, tarsal and metatarsal joints, and carpal, metacarpal joints, and the temporal mandibular joint.

23. The method of Claim 18 wherein said mesenchymal stem cells are autologous to the recipient.

24. The method of Claim 18 wherein said mesenchymal stem cells are allogeneic to the recipient.

25. A method of stabilizing an injured joint in an animal, comprising:
administering to said joint mesenchymal stem cells.

26. A method of protecting cartilage in a joint in an animal, comprising:

administering mesenchymal stem cells to said joint.

27. The method of Claim 26 wherein said mesenchymal stem cells are administered to said joint in conjunction with an acceptable pharmaceutical carrier.

28. A method of reducing joint pain in an animal, comprising:
administering mesenchymal stem cells to said joint., whereby
said mesenchymal stem cells differentiate into meniscal tissue.
29. The method of Claim 28 wherein said mesenchymal stem cells
are administered to said joint in conjunction with an acceptable
pharmaceutical carrier.
30. A method of preventing or reducing subchondral bone sclerosis
in a joint, comprising:
administering mesenchymal stem cells to said joint.
31. A method of preventing or reducing the formation of
osteophytes in a joint, comprising:
administering mesenchymal stem cells to said joint.
32. A method of repairing meniscal damage in a joint, comprising:
administering to said joint mesenchymal stem cells in an
amount effective to repair said meniscal damage in said joint.

1 / 6

Chondroprotective Repair Meniscus

FIG. 1A



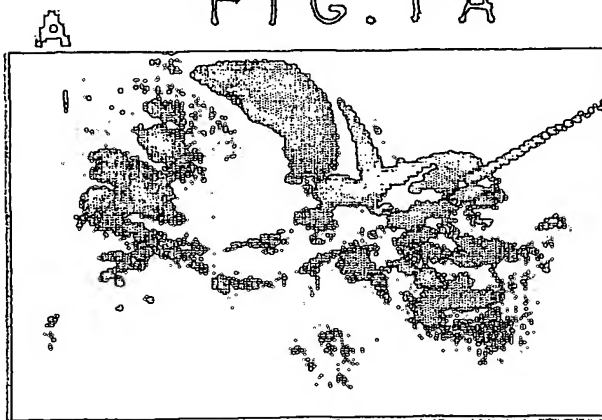

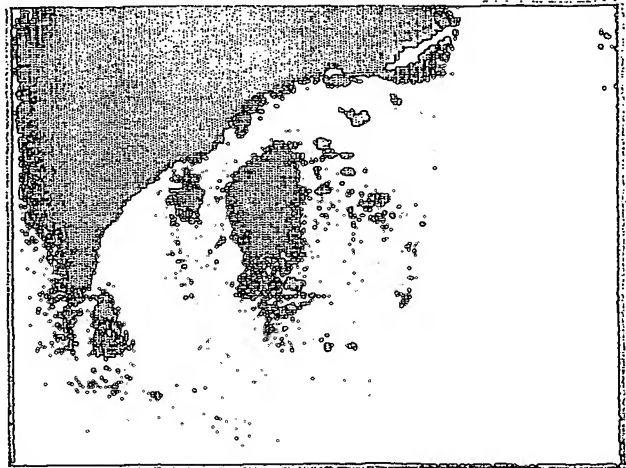

B FIG. 1B

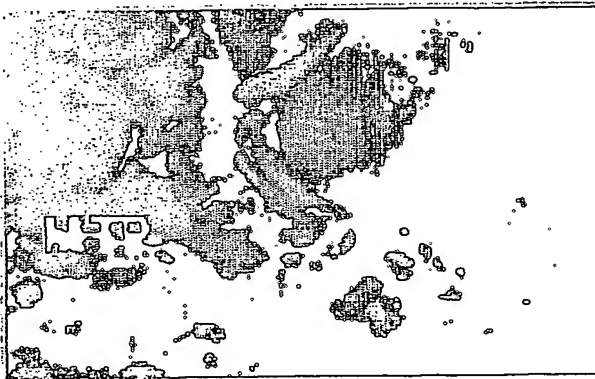

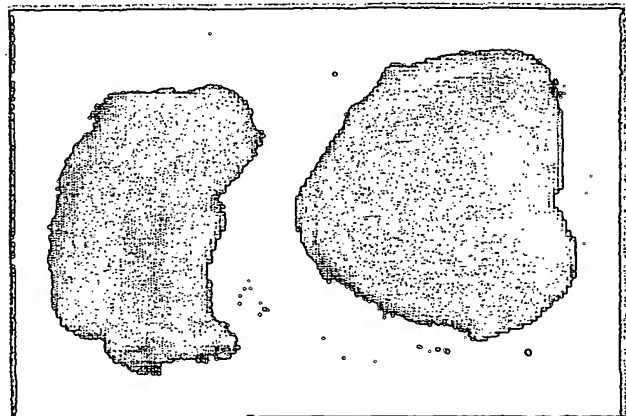

FIG. 1C



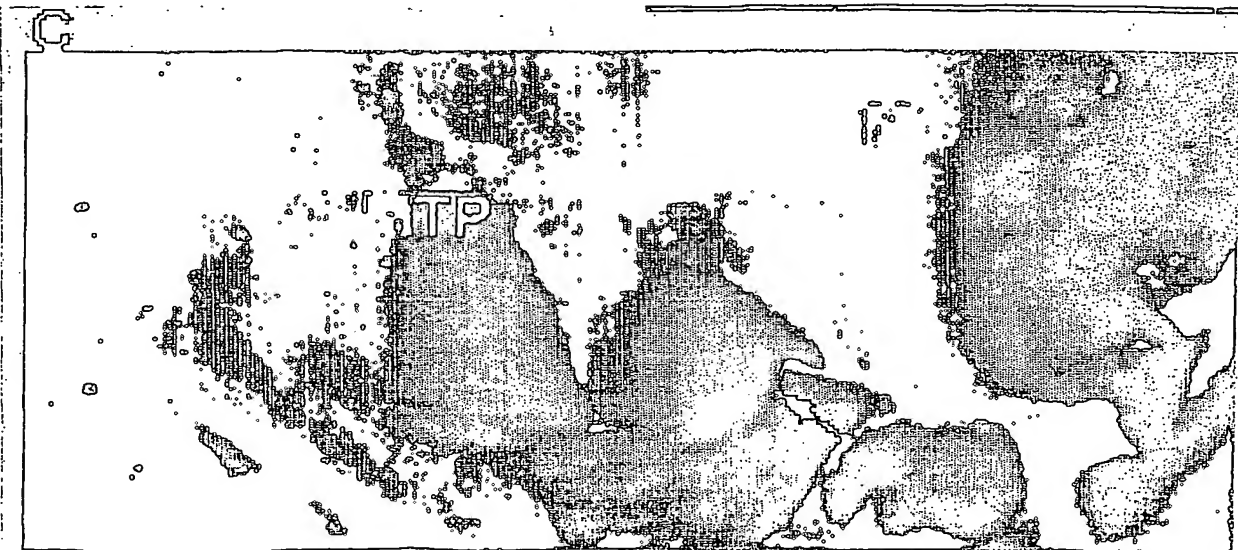

SUBSTITUTE SHEET (RULE 26)

FIG. 2

Condylar Lesions/Control (-MSC Joints)



Condylar Lesions/Test (+MSC Joints)

Unprotected Condyle

Protected Condyles



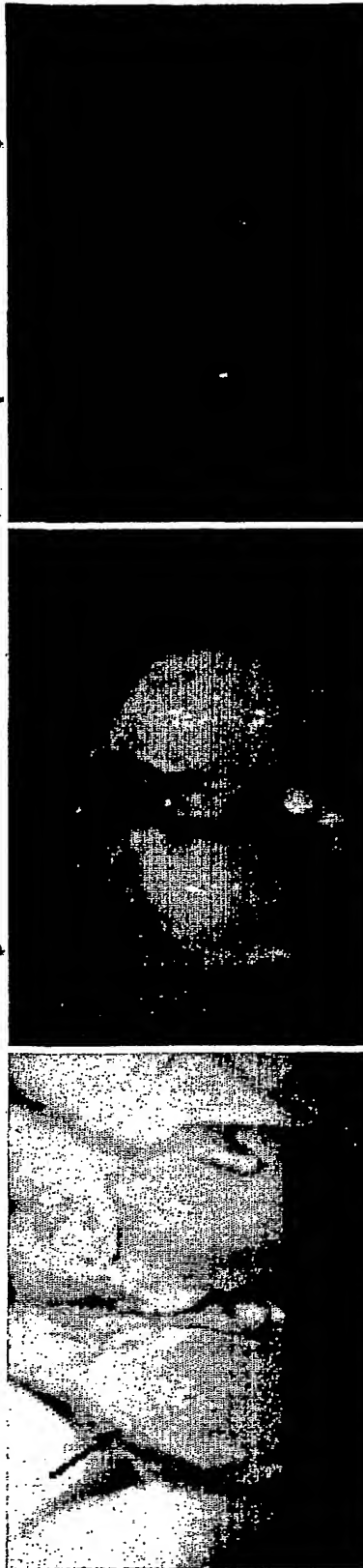

3 / 6

FIG. 3B



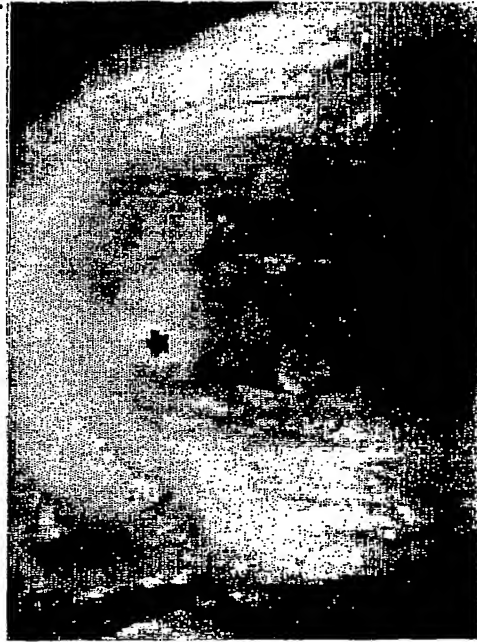

FIG. 3D

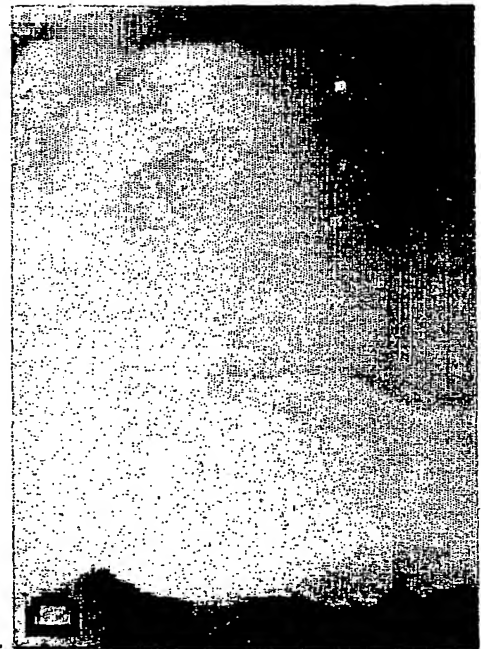

FIG. 3A



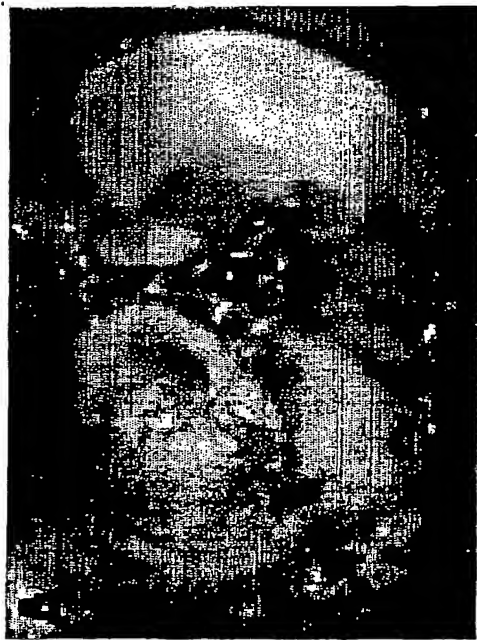

FIG. 3C

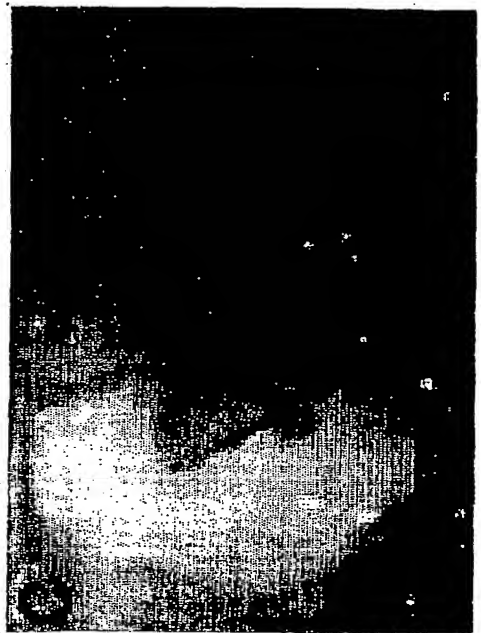

4 / 6

FIG. 4A FIG. 4B FIG. 4C



FIG. 4D FIG. 4E FIG. 4F



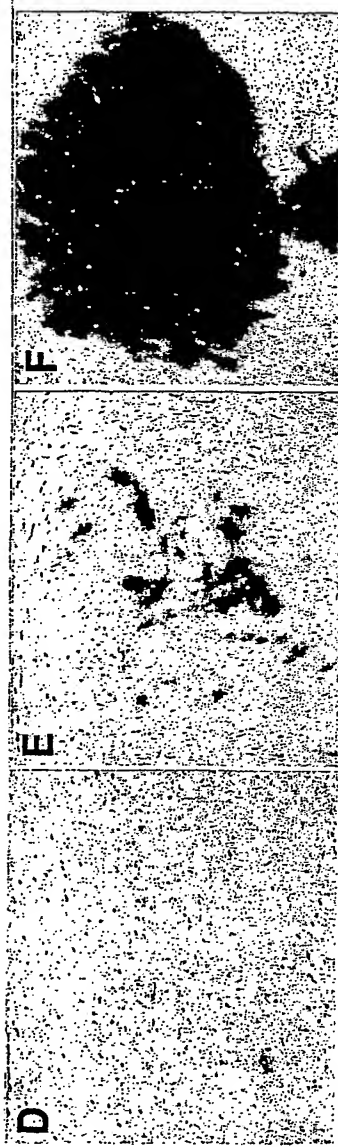

5 / 6

FIG. 5

Treated
HA + MSCs



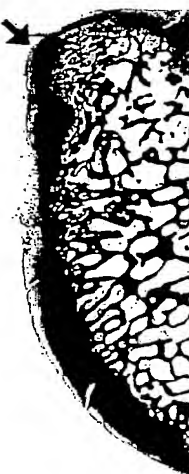

Control
HA

FIG. 6

Treated



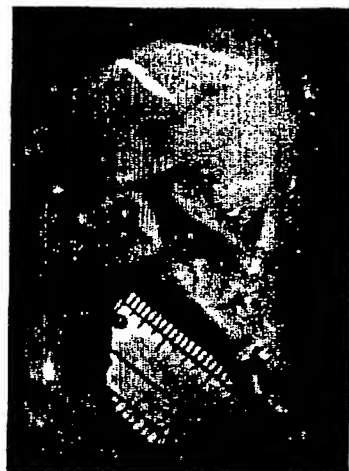

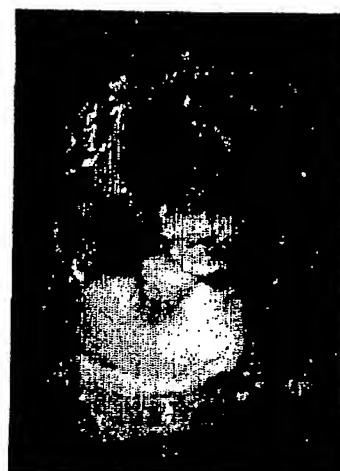

Control



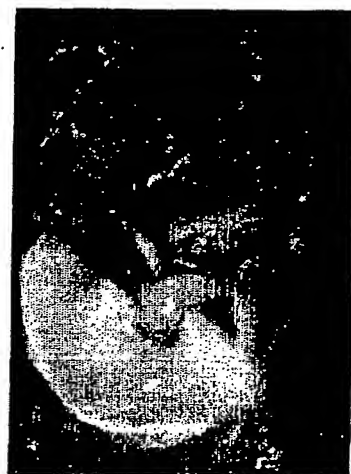

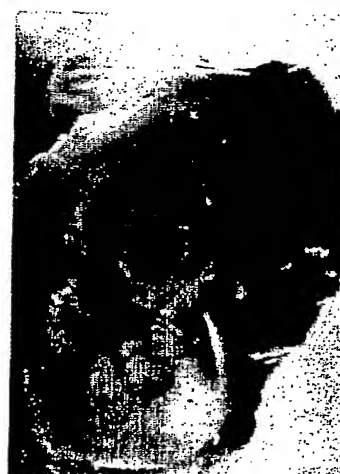

6 weeks

1 week

INTERNATIONAL SEARCH REPORT

Int. Application No

P. 01/13267

A. CLASSIFICATION OF SUBJECT MATTER

IPC 7 A61K35/12 A61K35/28 A61P19/02 //C12N5/10

According to International Patent Classification (IPC) or to both national classification and IPC

B. FIELDS SEARCHED

Minimum documentation searched (classification system followed by classification symbols)

IPC 7 C12N

Documentation searched other than minimum documentation to the extent that such documents are included in the fields searched

Electronic data base consulted during the international search (name of data base and, where practical, search terms used)

BIOSIS, EPO-Internal, INSPEC, PAJ, WPI Data, MEDLINE, EMBASE, LIFESCIENCES

C. DOCUMENTS CONSIDERED TO BE RELEVANT

Category *	Citation of document, with indication, where appropriate, of the relevant passages	Relevant to claim No.
X	WO 98 51317 A (OSIRIS THERAPEUTICS) 19 November 1998 (1998-11-19) page 43 -page 47 ---	1-32
X	WO 99 02654 A (DEPUY ORTHOPAEDICS) 21 January 1999 (1999-01-21) page 32 -page 36 ---	1-32
X	WO 99 46366 A (OSIRIS THERAPEUTICS) 16 September 1999 (1999-09-16) page 35 -page 36 --- -/--	1-32

☒ Further documents are listed in the continuation of box C.☒ Patent family members are listed in annex.

* Special categories of cited documents :

- *A* document defining the general state of the art which is not considered to be of particular relevance
- *E* earlier document but published on or after the international filing date
- *L* document which may throw doubts on priority claim(s) or which is cited to establish the publication date of another citation or other special reason (as specified)
- *O* document referring to an oral disclosure, use, exhibition or other means
- *P* document published prior to the international filing date but later than the priority date claimed

T later document published after the international filing date or priority date and not in conflict with the application but cited to understand the principle or theory underlying the invention

X document of particular relevance; the claimed invention cannot be considered novel or cannot be considered to involve an inventive step when the document is taken alone

Y document of particular relevance; the claimed invention cannot be considered to involve an inventive step when the document is combined with one or more other such documents, such combination being obvious to a person skilled in the art.

Z document member of the same patent family

Date of the actual completion of the international search

19 December 2001

Date of mailing of the international search report

16/01/2002

Name and mailing address of the ISA

European Patent Office, P.B. 5818 Patentlaan 2
NL - 2280 HV Rijswijk
Tel. (+31-70) 340-2040, Tx. 31 651 epo nl,
Fax: (+31-70) 340-3016

Authorized officer

Moreau, J

INTERNATIONAL SEARCH REPORT

Int. Application No.

P. 01/13267

C.(Continuation) DOCUMENTS CONSIDERED TO BE RELEVANT		
Category *	Citation of document, with indication, where appropriate, of the relevant passages	Relevant to claim No.
X	<p>BARRY FRANK P ET AL: "Chondrogenic differentiation of mesenchymal stem cells on matrices of hyaluronan derivatives." INTERNATIONAL CONGRESS SERIES, no. 1196, 2000, pages 247-253, XP001042154 Symposium on New Frontiers in Medical Sciences: Redefining Hyaluronan; Padua, Italy; June 17-19, 1999, Redefining hyaluronan. 2000 Elsevier Science B.V. Sara Burgerhartstraat 25, 1000 AE, Amsterdam, Netherlands ISBN: 0-444-50357-9 the whole document</p>	1-32
X	<p>WALSH CHRISTOPHER J ET AL: "Meniscus regeneration in a rabbit partial meniscectomy model." TISSUE ENGINEERING, vol. 5, no. 4, August 1999 (1999-08), pages 327-337, XP001042152 ISSN: 1076-3279 the whole document</p>	1-32

INTERNATIONAL SEARCH REPORT

Information on patent family members

Int. Patent No. 01/13267

P. 01/13267

Patent document cited in search report		Publication date		Patent family member(s)	Publication date
WO 9851317	A	19-11-1998	AU EP WO	7481098 A 0989855 A1 9851317 A1	08-12-1998 05-04-2000 19-11-1998
WO 9902654	A	21-01-1999	US AU EP WO	6200606 B1 8404098 A 1007632 A1 9902654 A1	13-03-2001 08-02-1999 14-06-2000 21-01-1999
WO 9946366	A	16-09-1999	AU EP WO	2904299 A 1062321 A1 9946366 A1	27-09-1999 27-12-2000 16-09-1999

THIS PAGE LEFT BLANK

**This Page is Inserted by IFW Indexing and Scanning
Operations and is not part of the Official Record**

BEST AVAILABLE IMAGES

Defective images within this document are accurate representations of the original documents submitted by the applicant.

Defects in the images include but are not limited to the items checked:

☐ **BLACK BORDERS**

☐ **IMAGE CUT OFF AT TOP, BOTTOM OR SIDES**

☒ **FADED TEXT OR DRAWING**

☒ **BLURRED OR ILLEGIBLE TEXT OR DRAWING**

☐ **SKEWED/SLANTED IMAGES**

☐ **COLOR OR BLACK AND WHITE PHOTOGRAPHS**

☐ **GRAY SCALE DOCUMENTS**

☒ **LINES OR MARKS ON ORIGINAL DOCUMENT**

☐ **REFERENCE(S) OR EXHIBIT(S) SUBMITTED ARE POOR QUALITY**

☐ **OTHER:** _____

IMAGES ARE BEST AVAILABLE COPY.

As rescanning these documents will not correct the image problems checked, please do not report these problems to the IFW Image Problem Mailbox.

THIS PAGE LEFT BLANK